

FIG - 10

Figure 10

10005569 - 10005569

11

v2

T1

T1







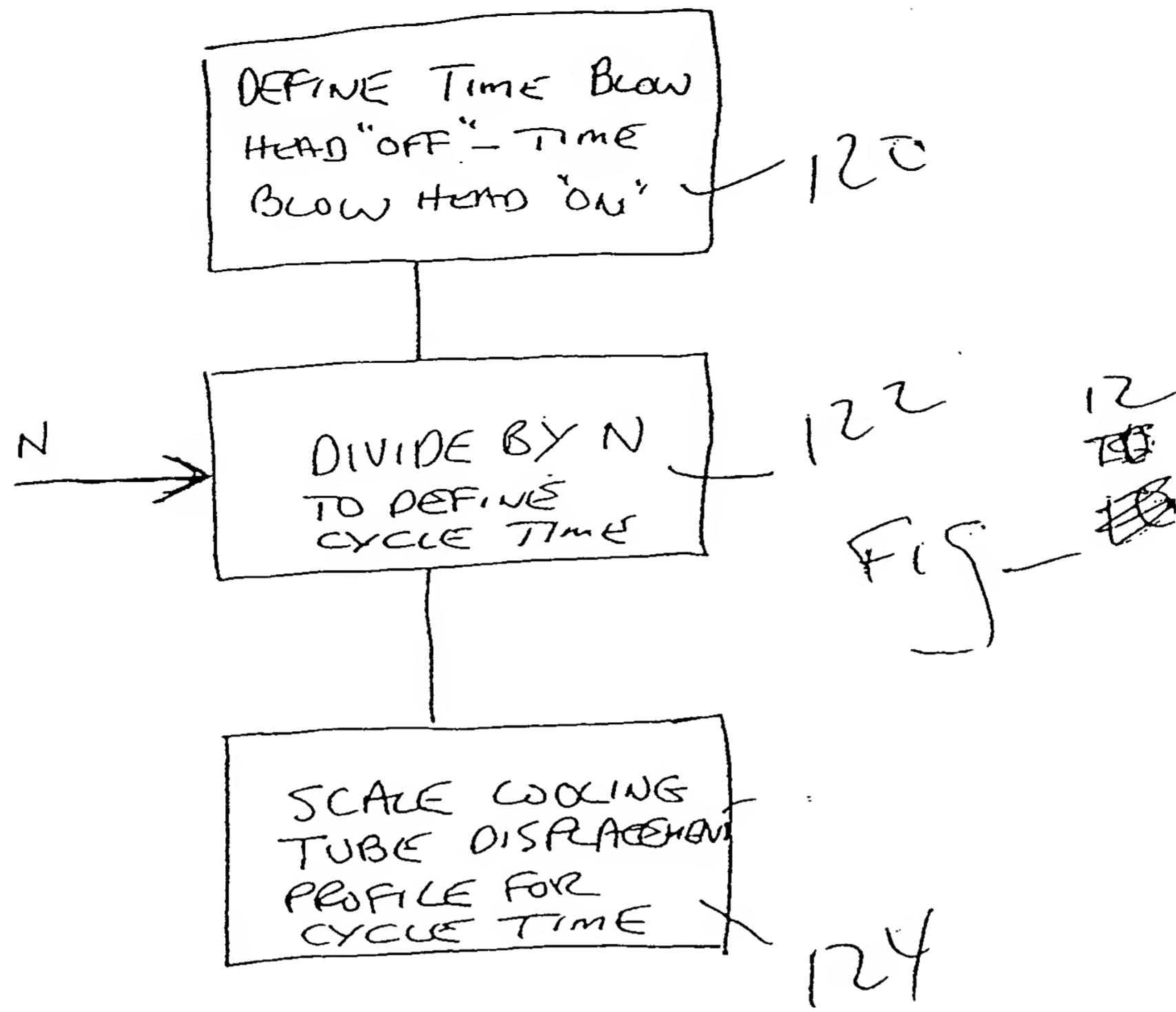

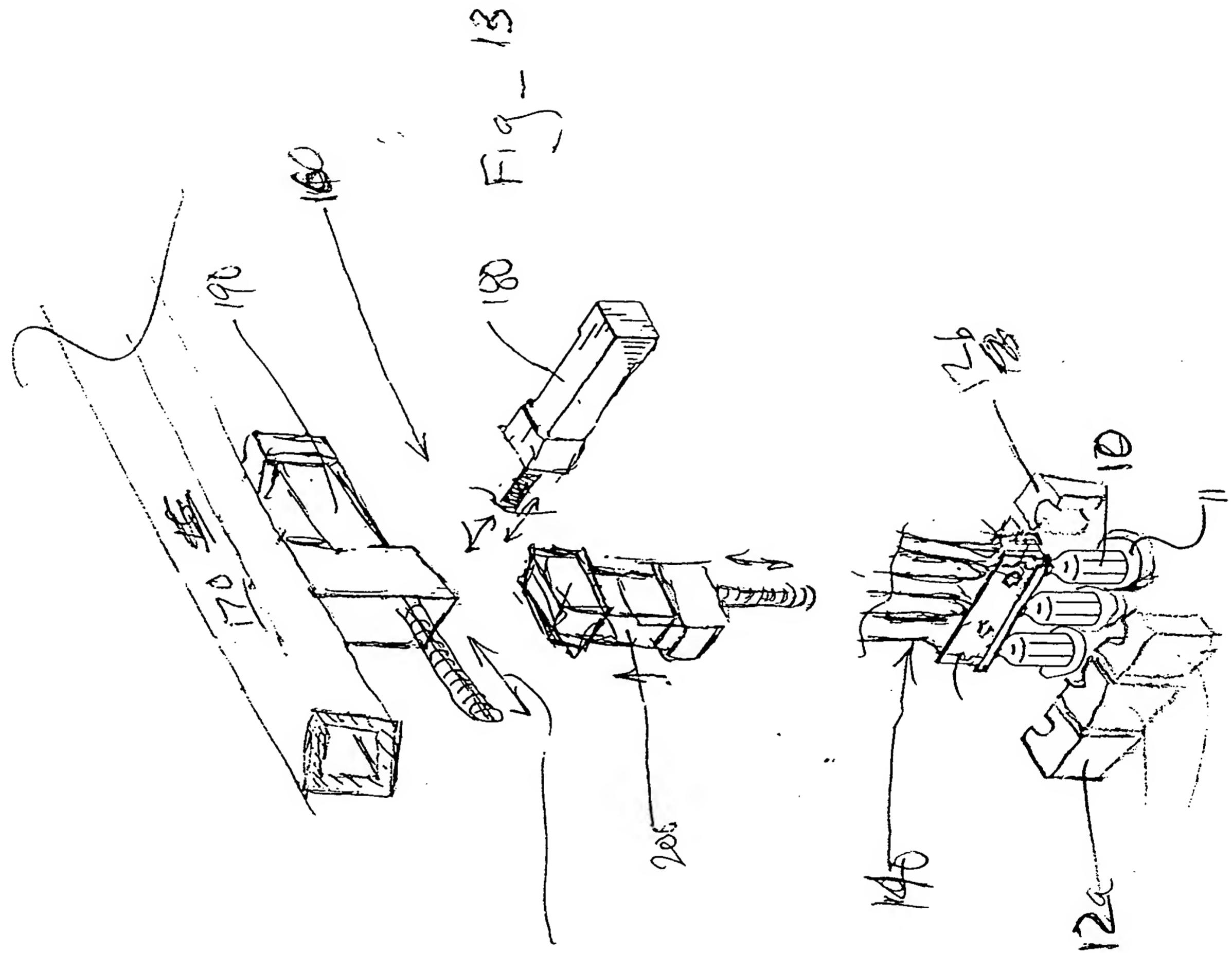

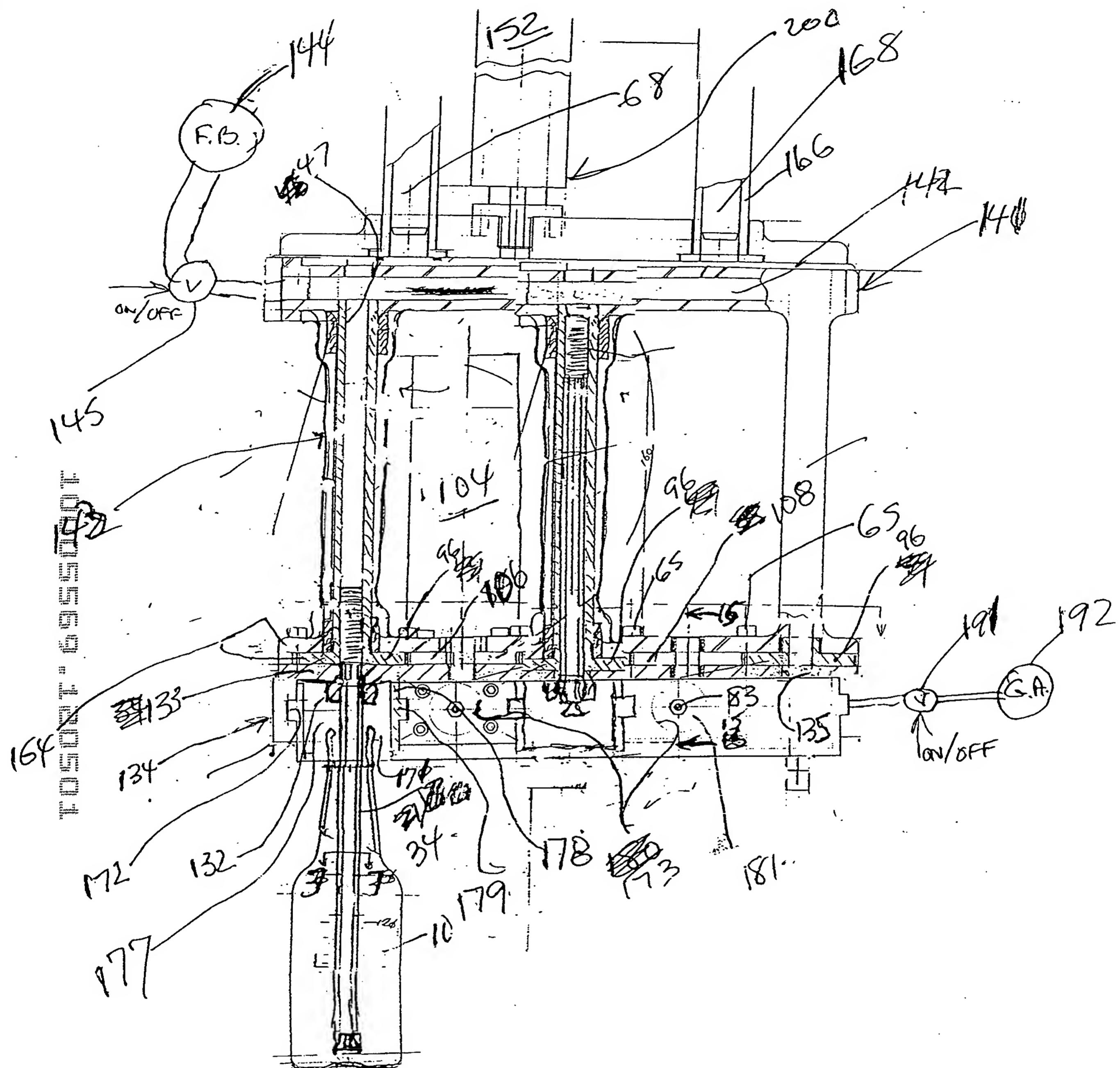

Fig - 14





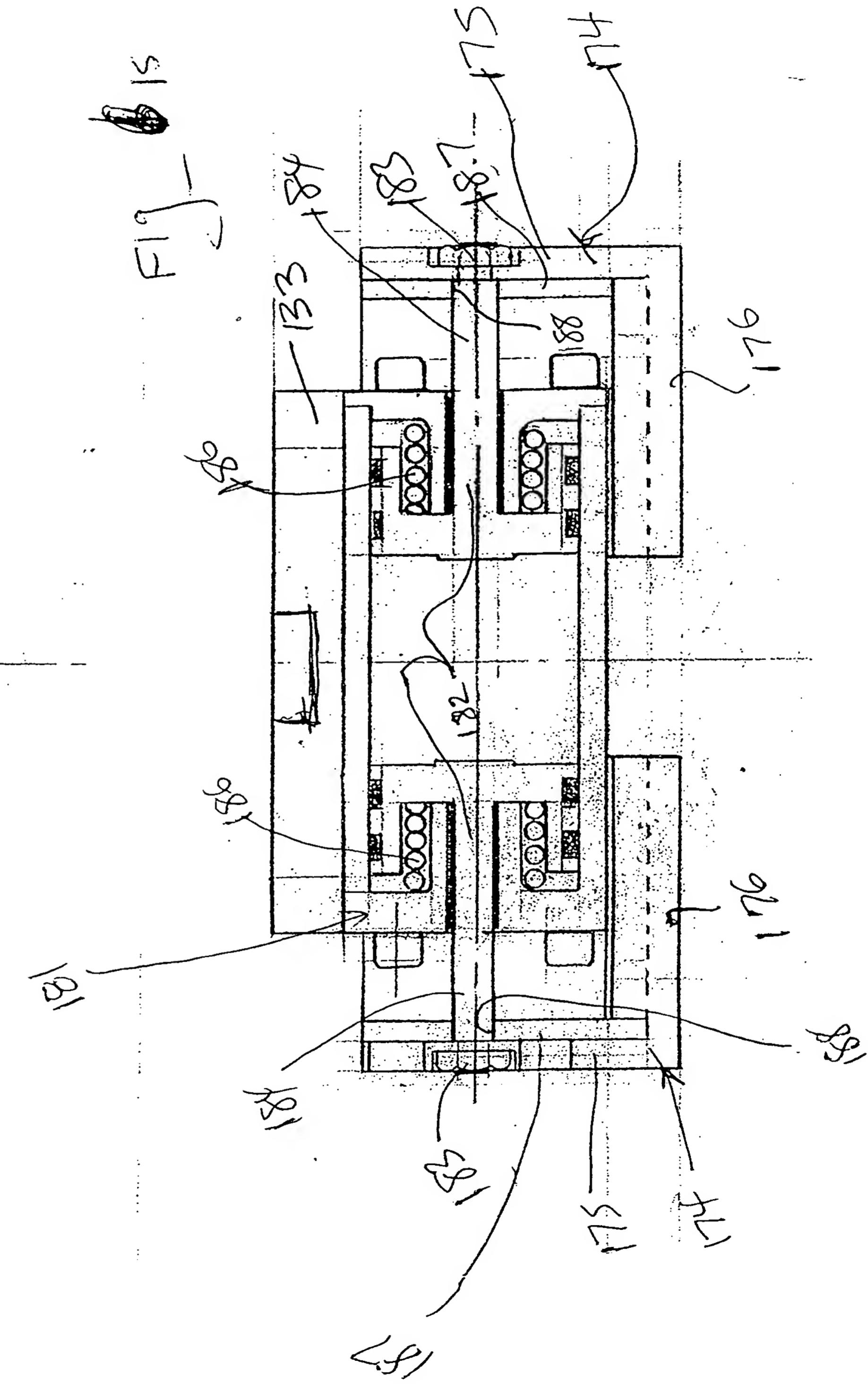

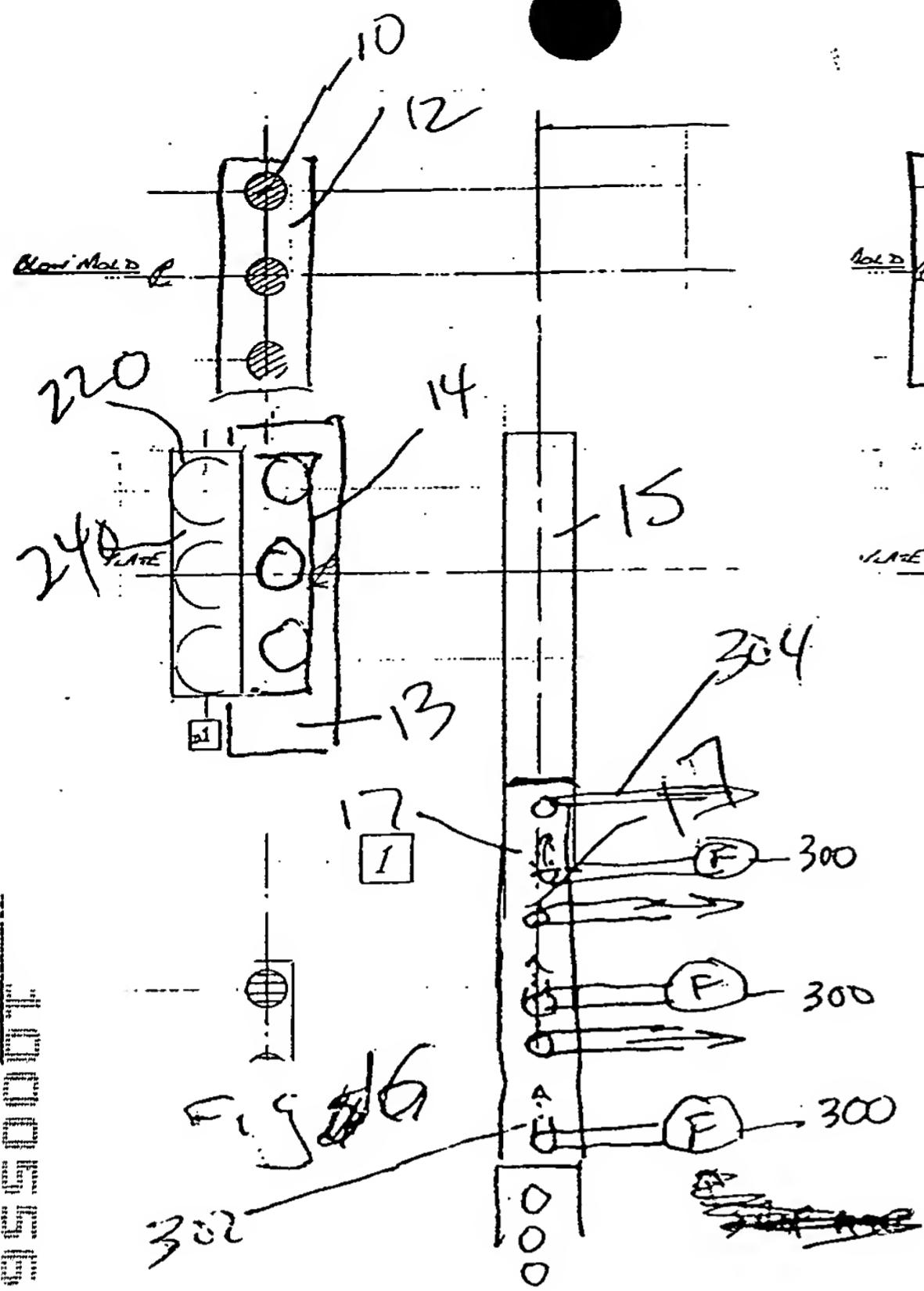

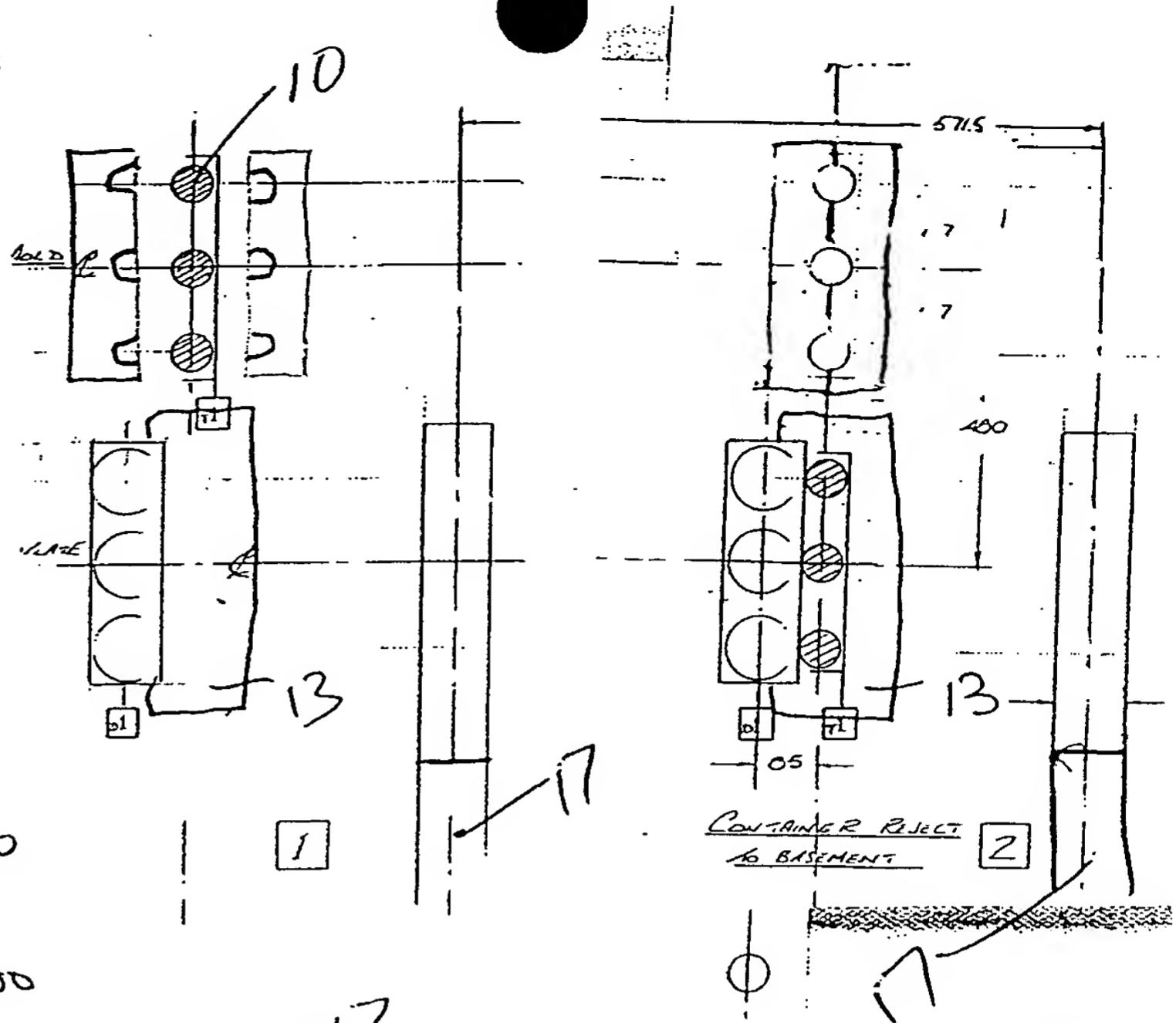

1.0005569 - the Descript



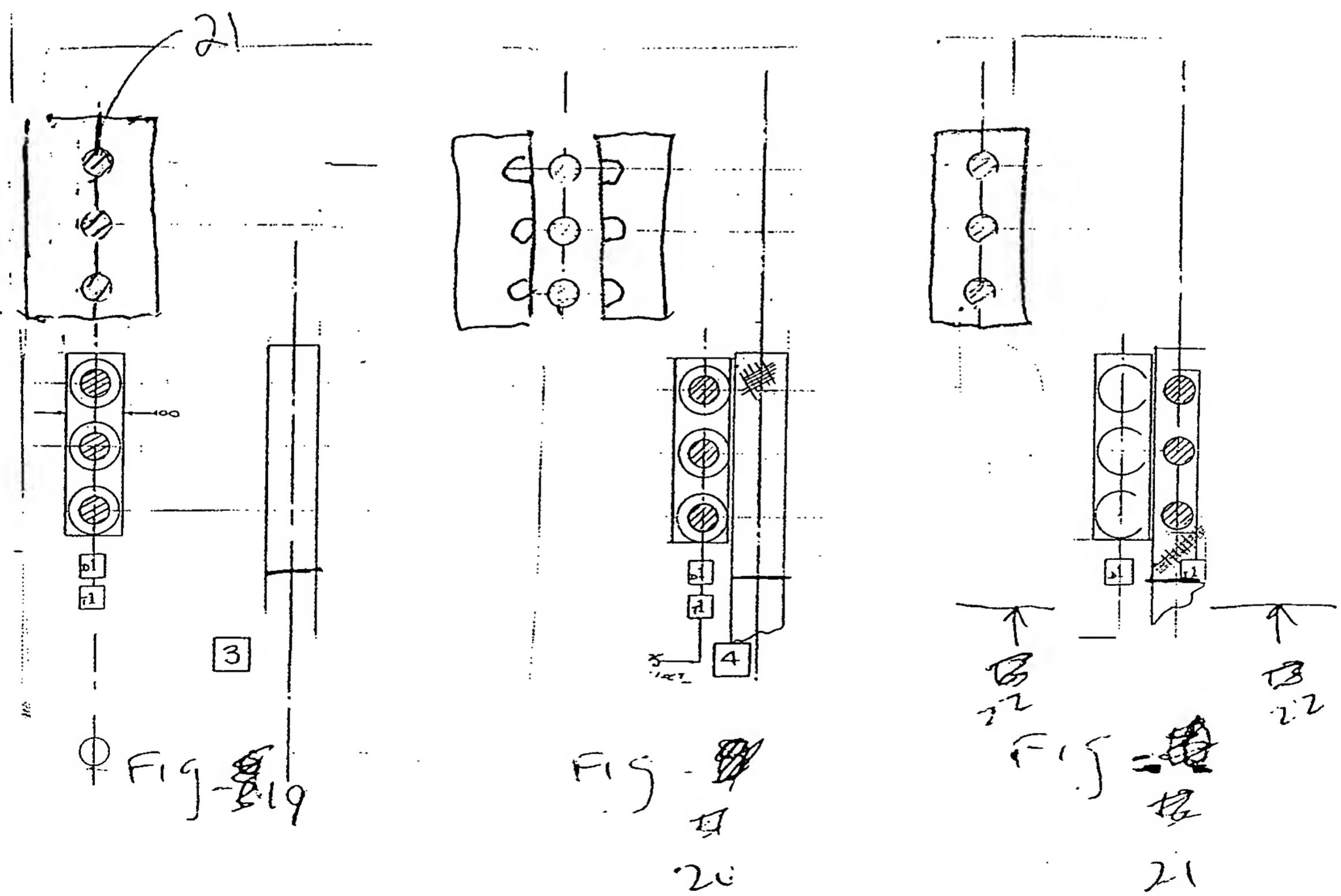

10005555 100501

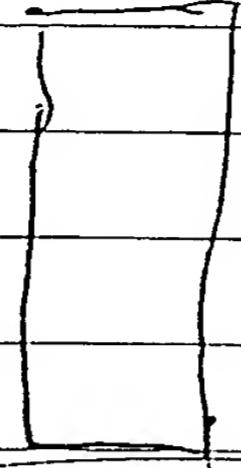

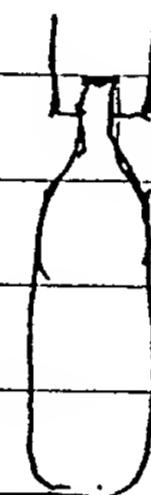

FIG 4422

FIGURE 25

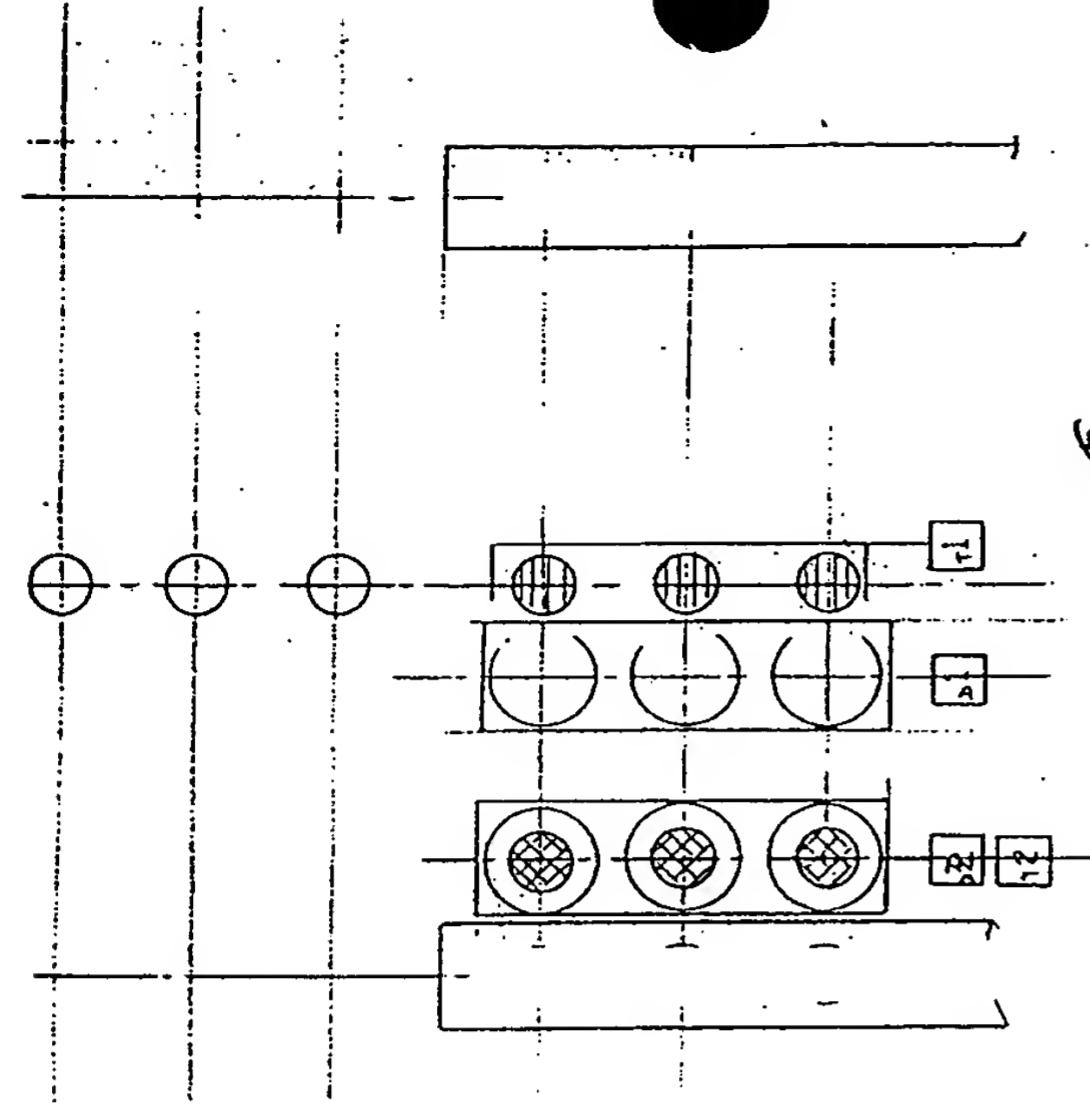

Fig 25

FIGURE 26

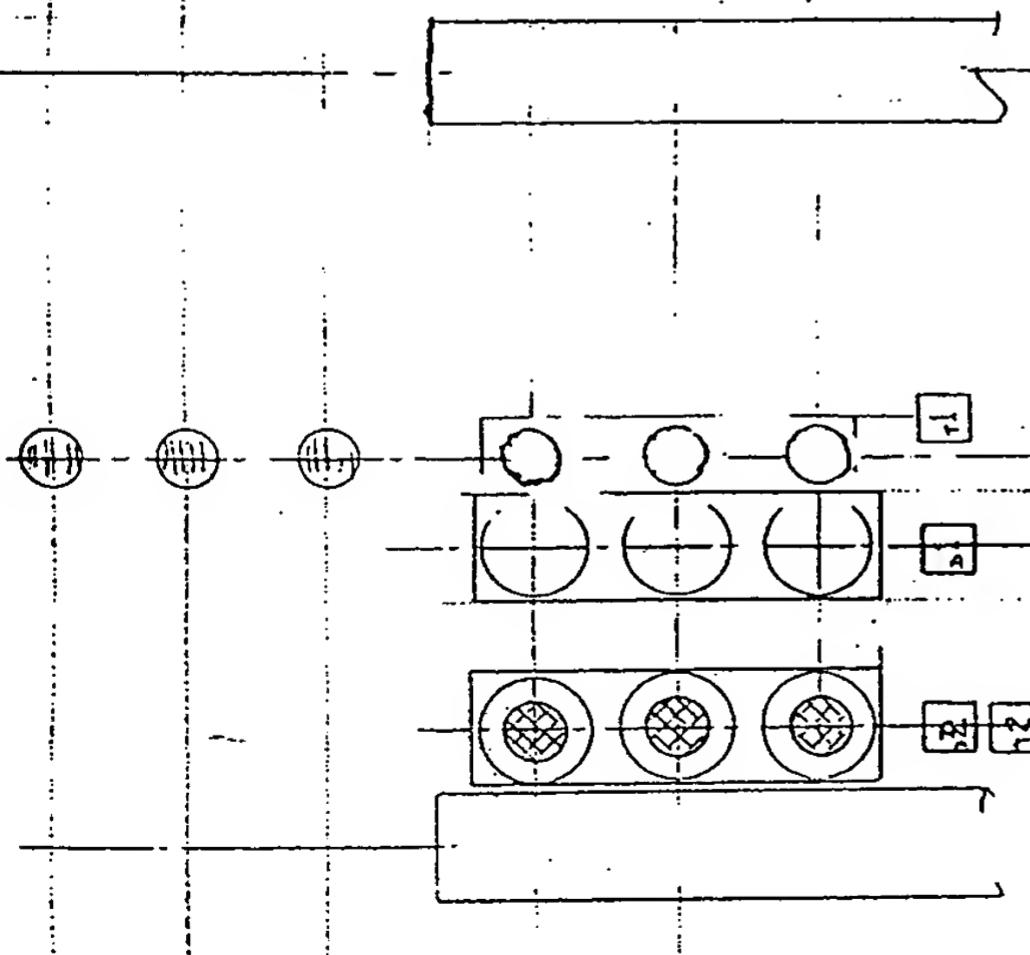

Fig 26

Fig 26

FIGURE 27

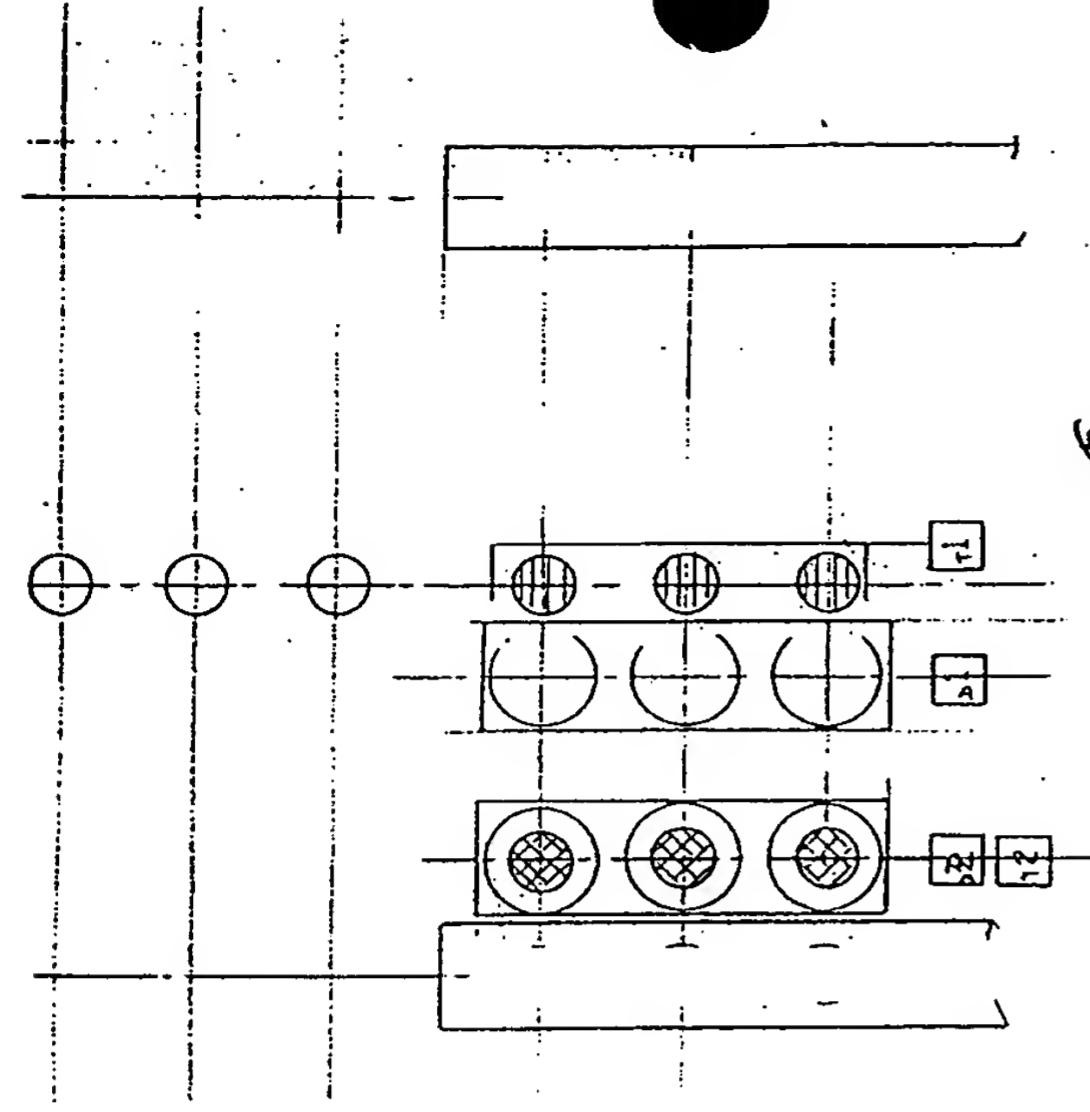

Fig 27

FIGURE 28

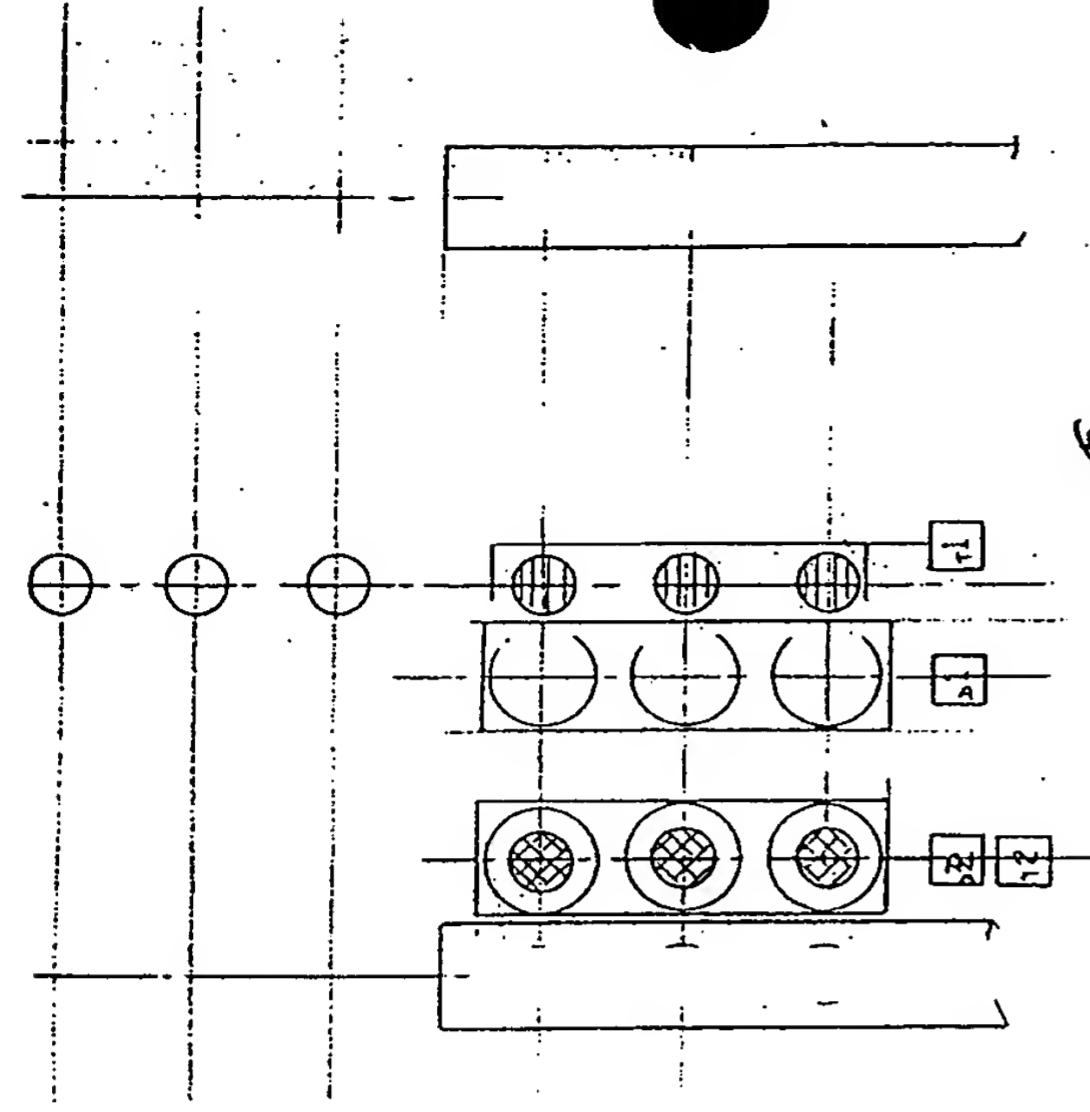

Fig 28

FIGURE 29

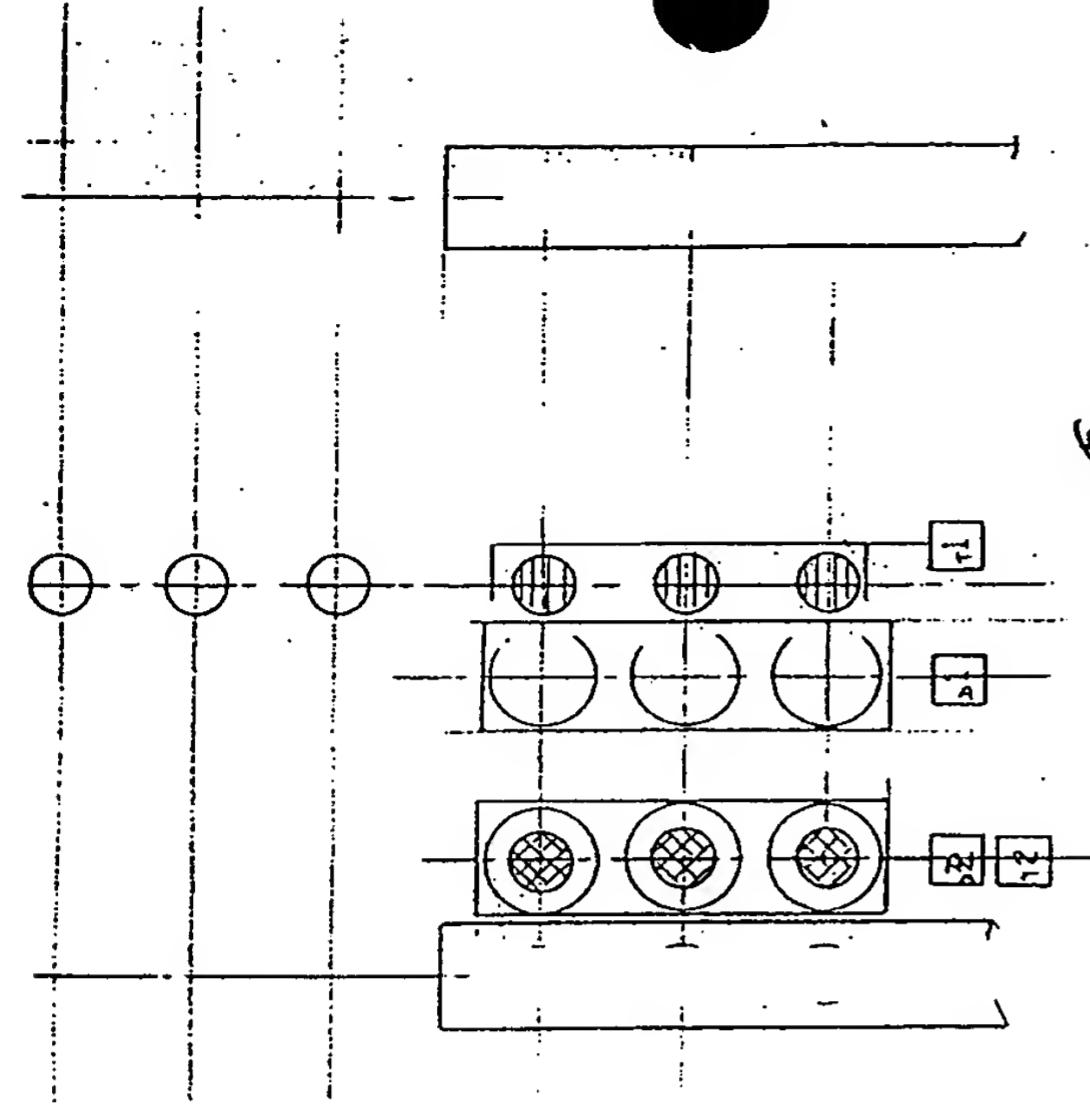

Fig 29

Fig 29

FIGURE 30

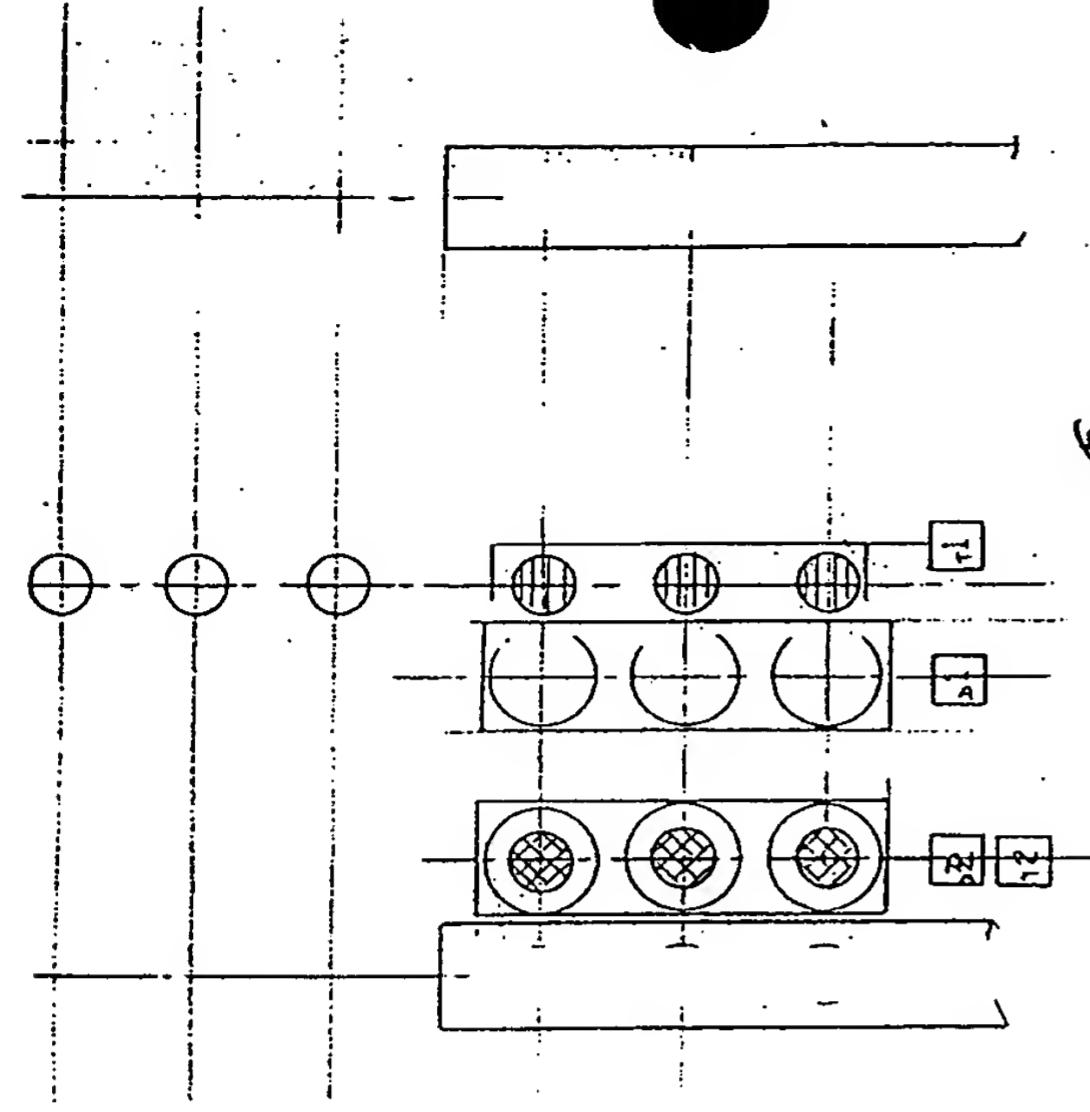

Fig 30

Fig 30

FIGURE 31

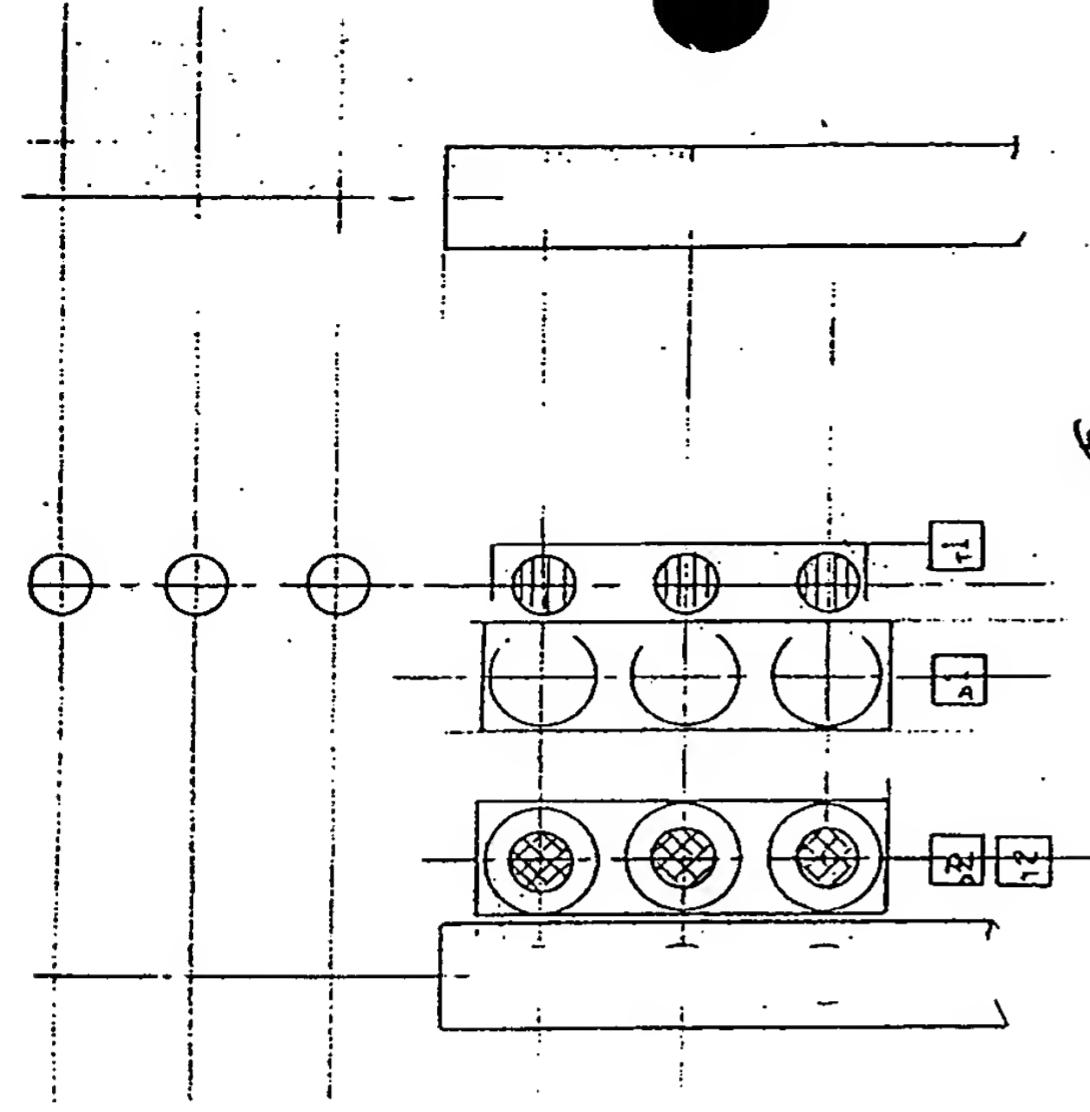

Fig 31

Fig 31

FIGURE 32

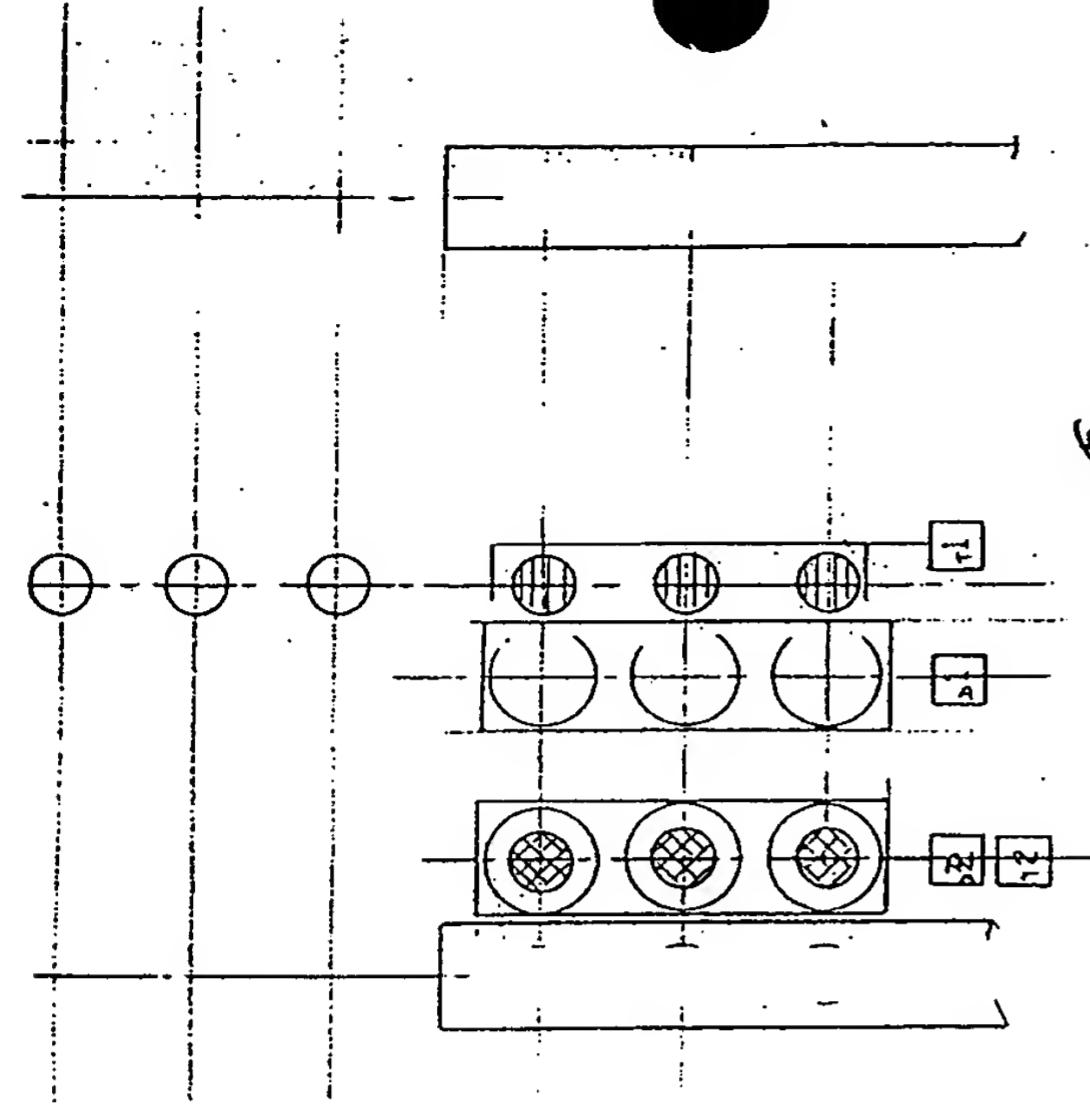

Fig 32

Fig 32

FIGURE 33

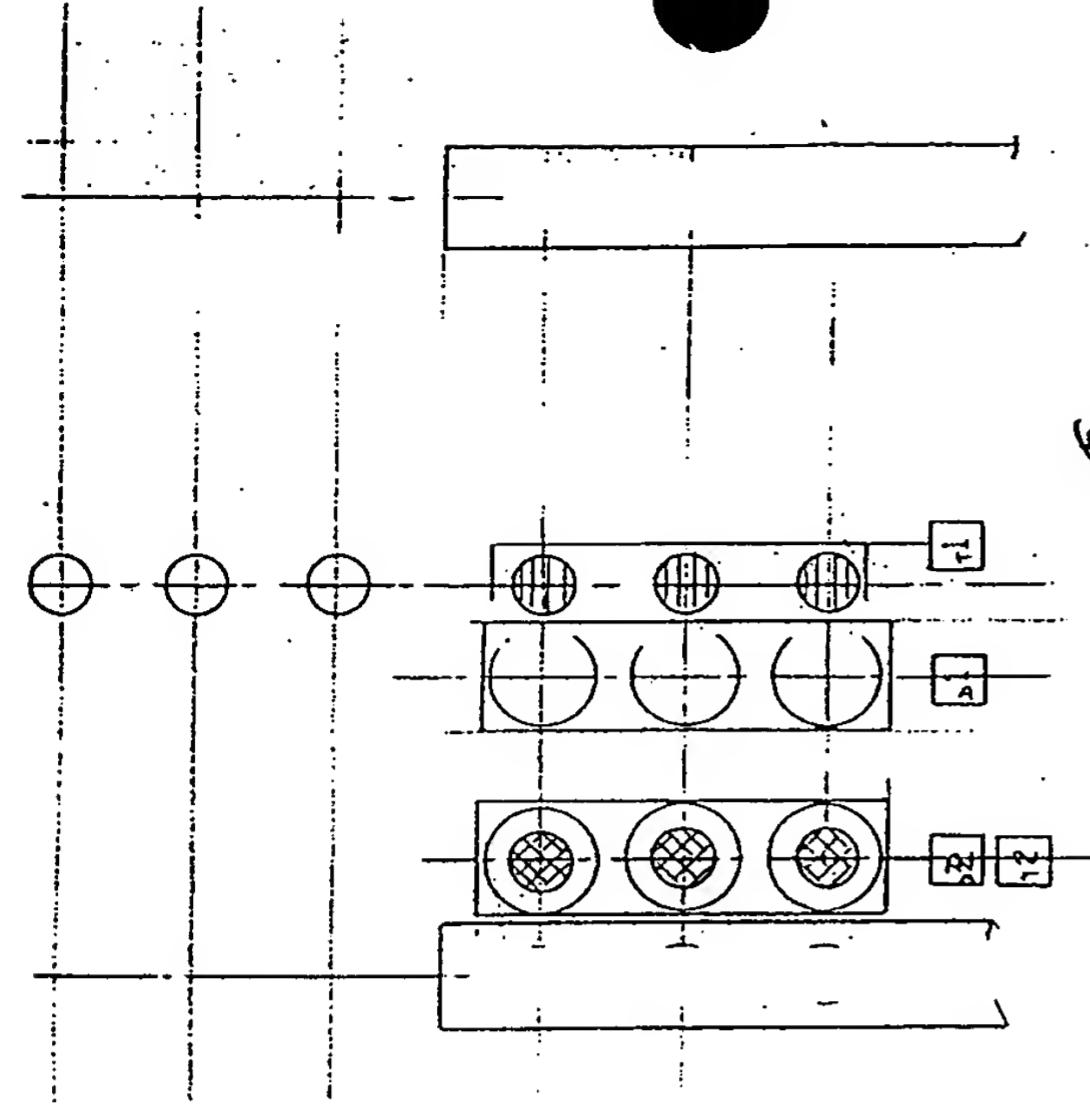

Fig 33

Fig 33

FIGURE 34

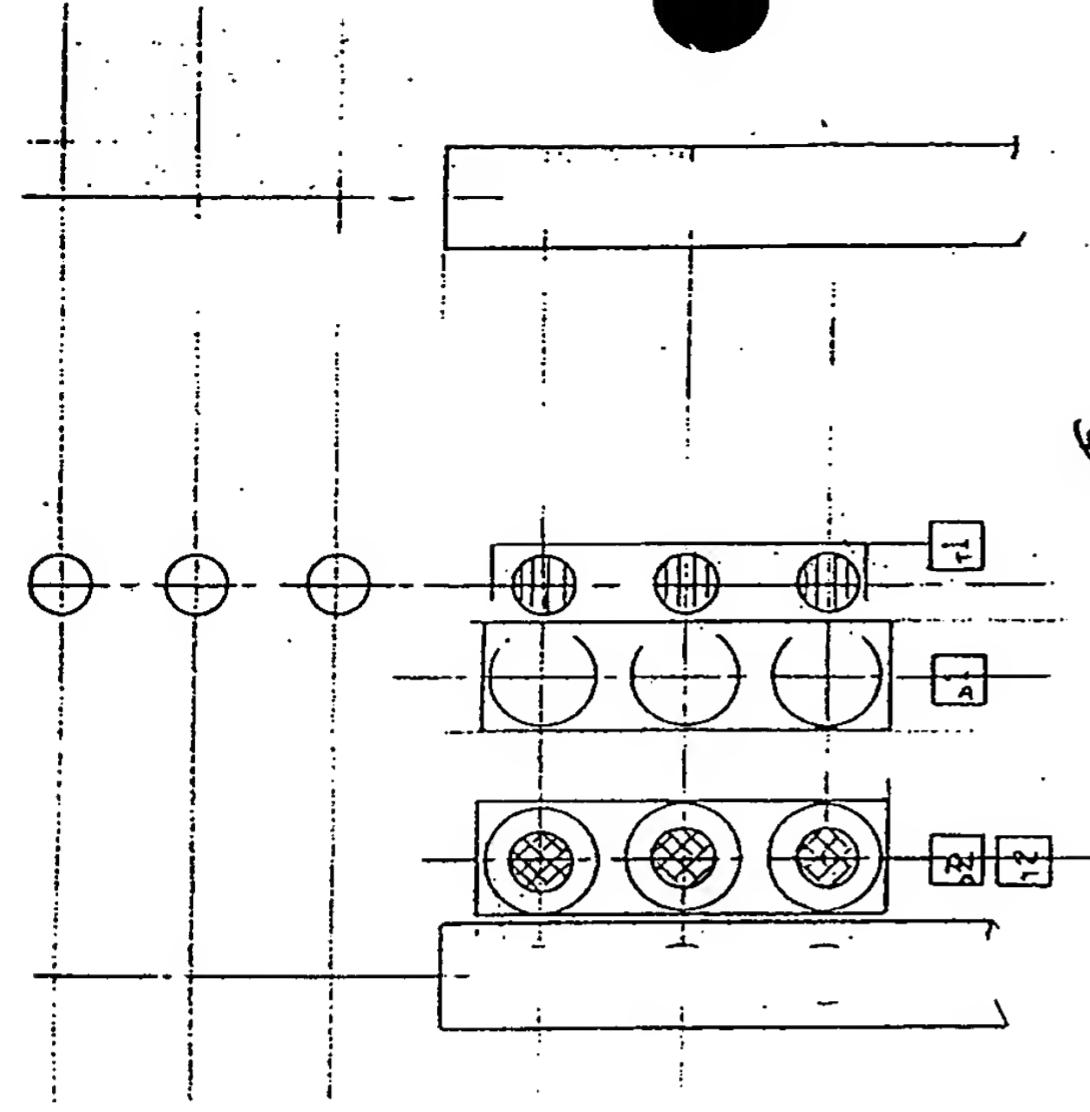

Fig 34

Fig 34

FIGURE 35

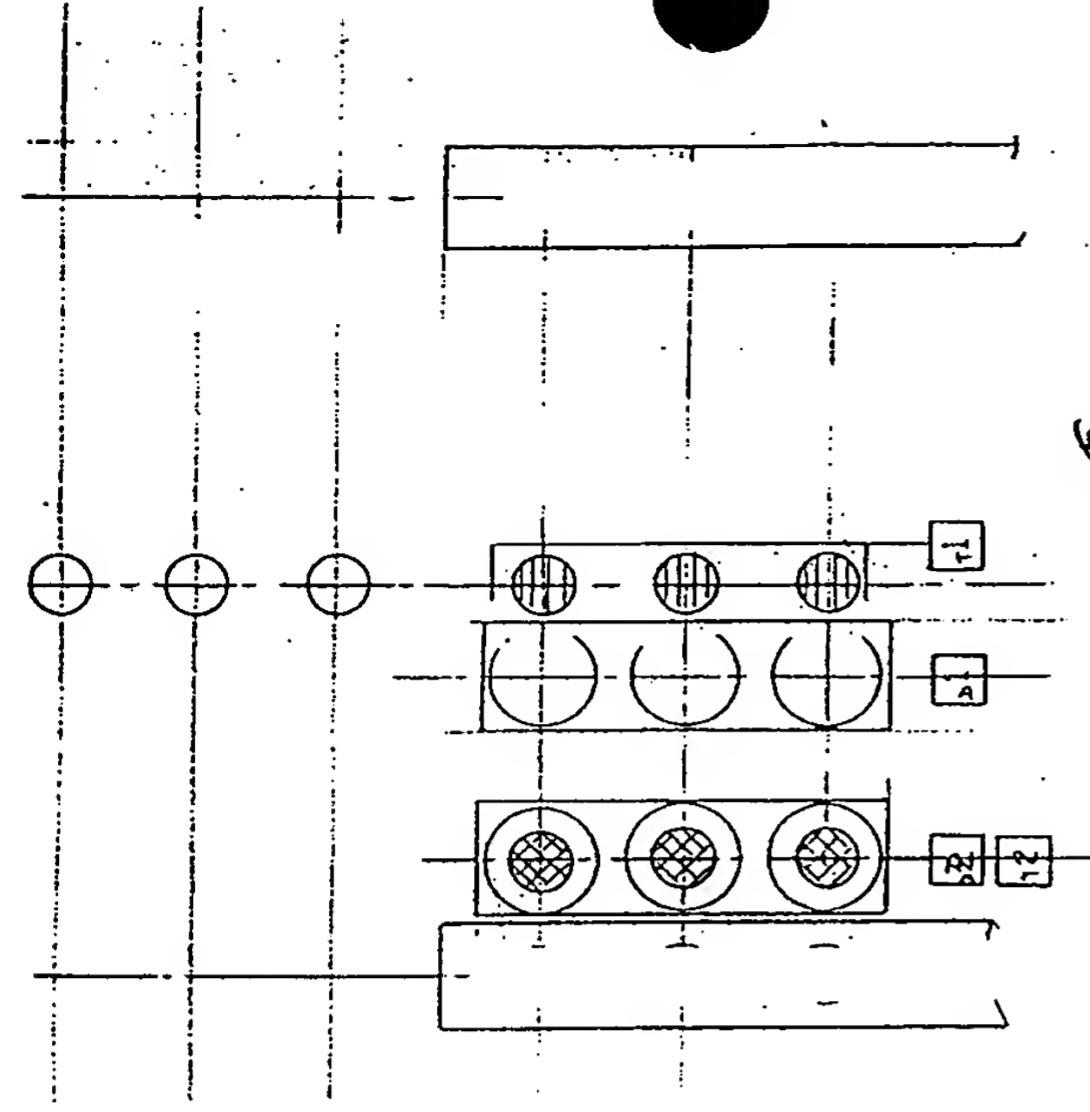

Fig 35

Fig 35

FIGURE 36

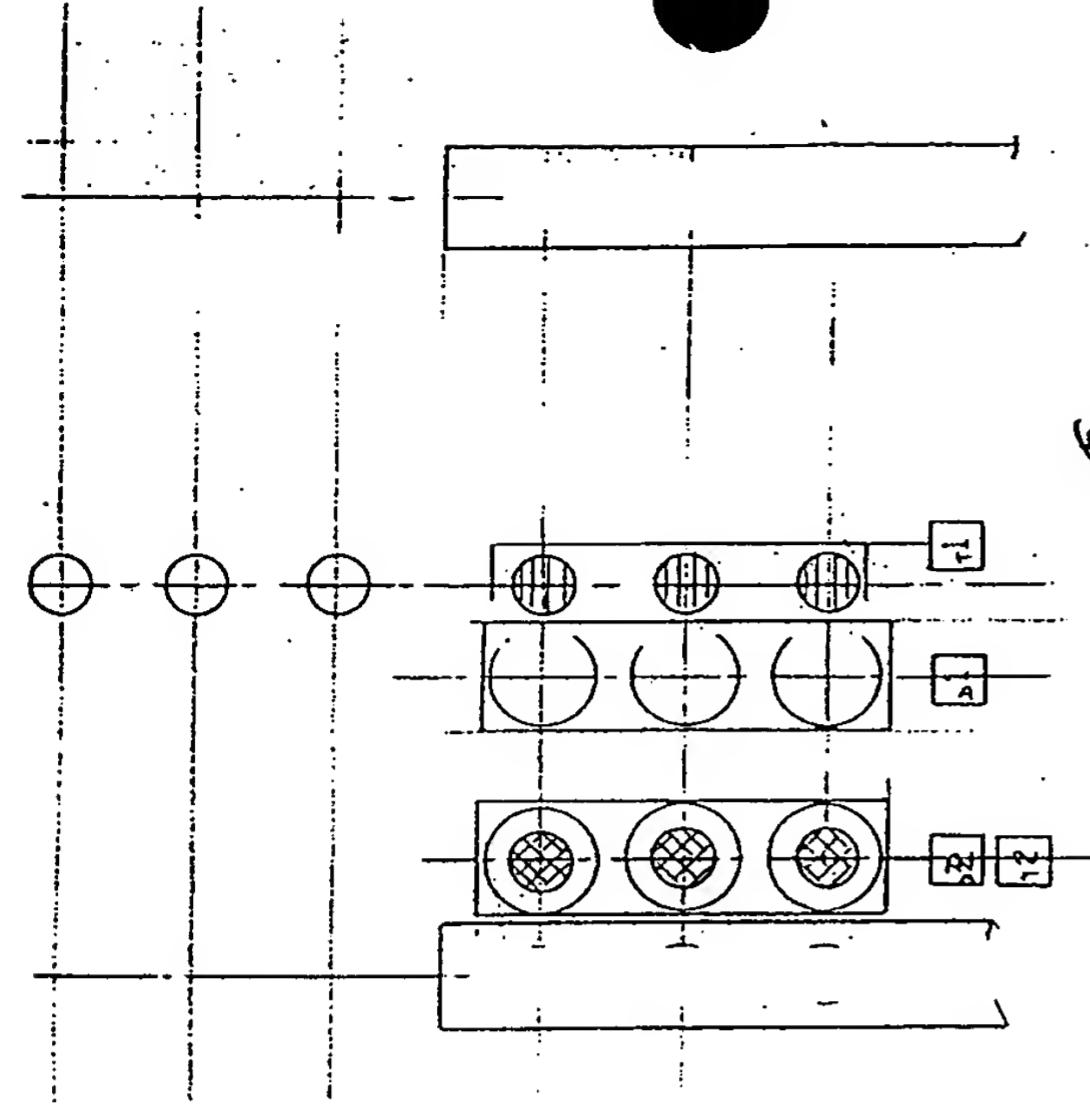

Fig 36

Fig 36

FIGURE 37

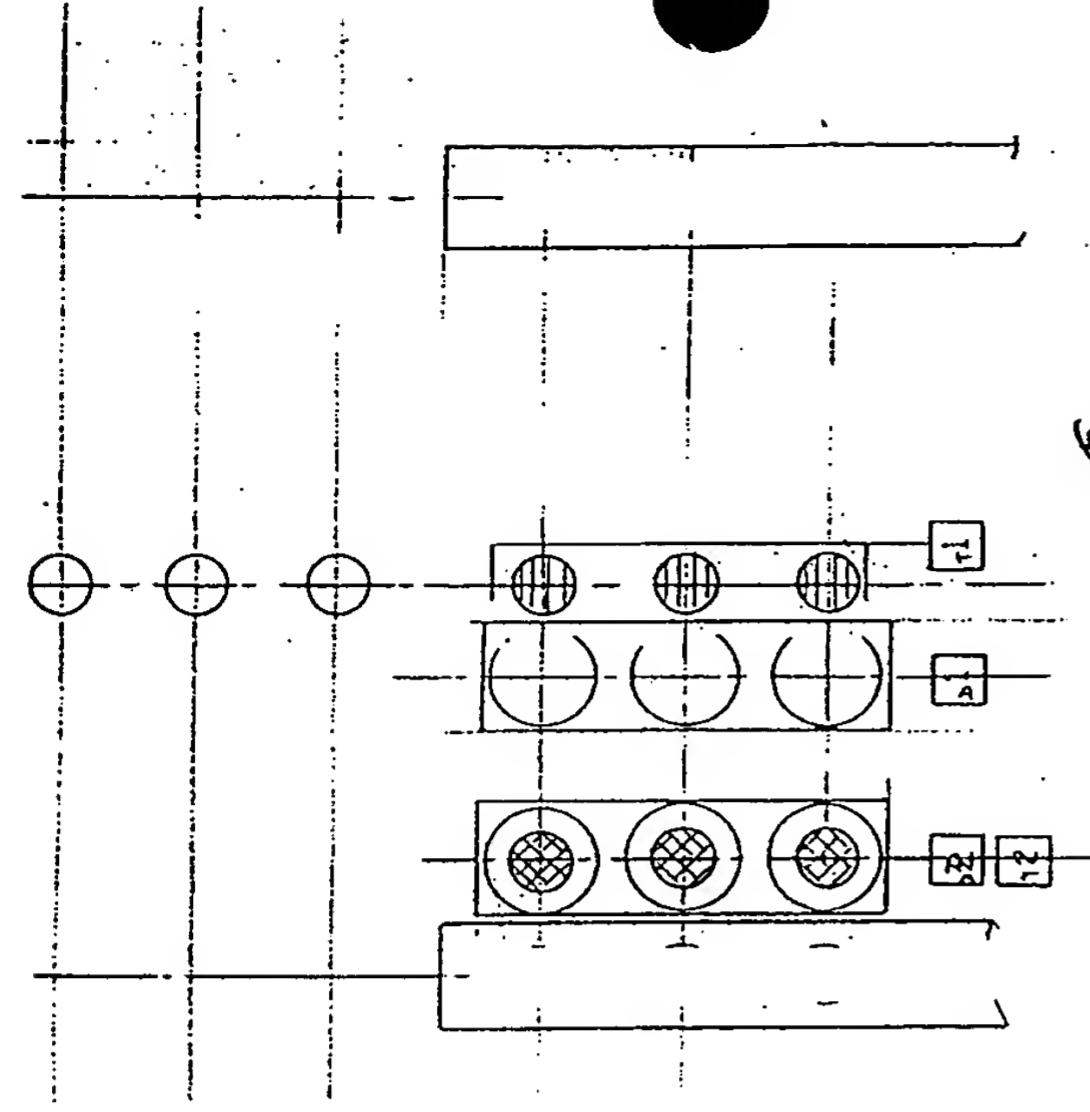

Fig 37

Fig 37

FIGURE 38

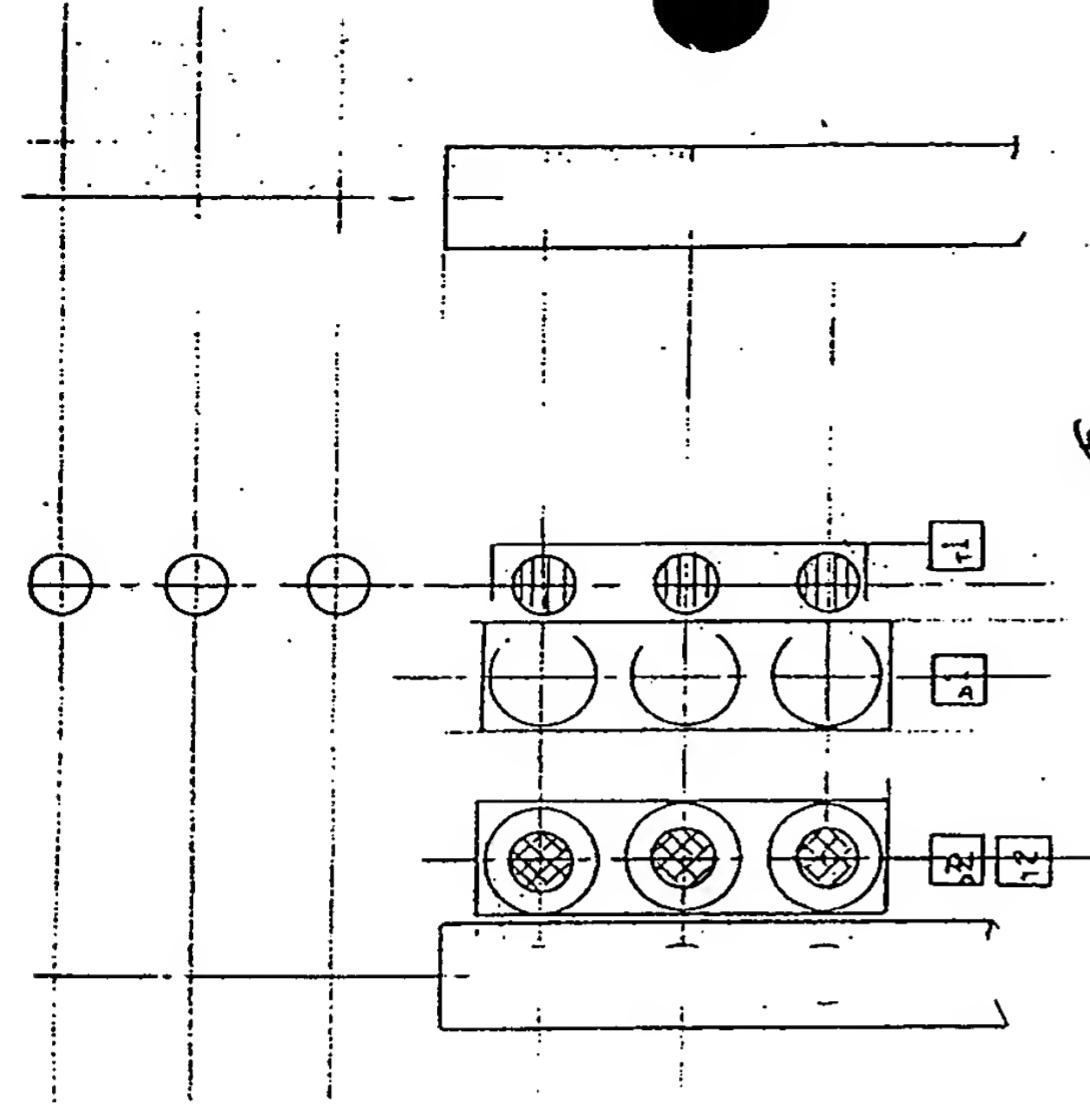

Fig 38

Fig 38

FIGURE 39

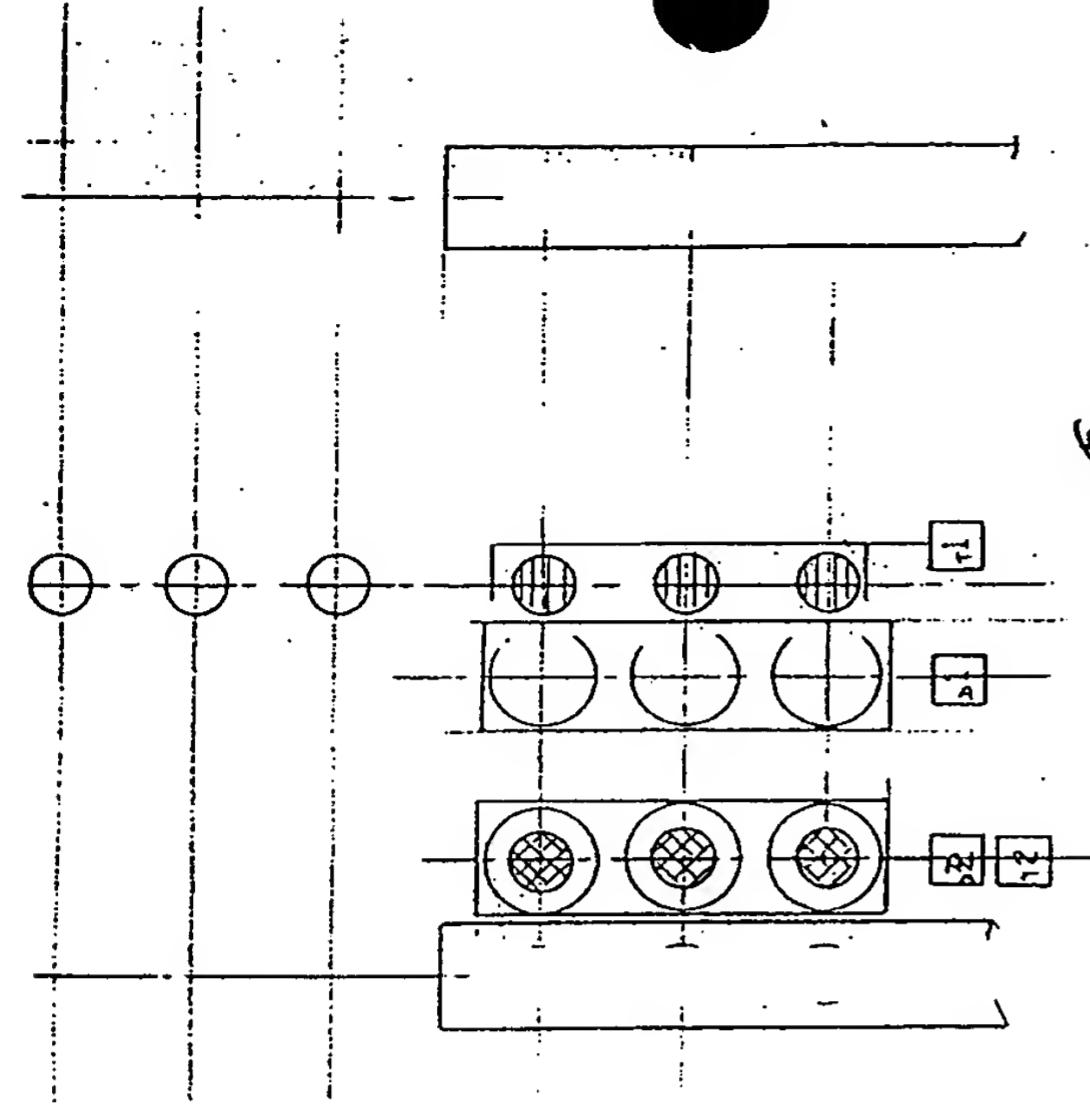

Fig 39

Fig 39

FIGURE 40

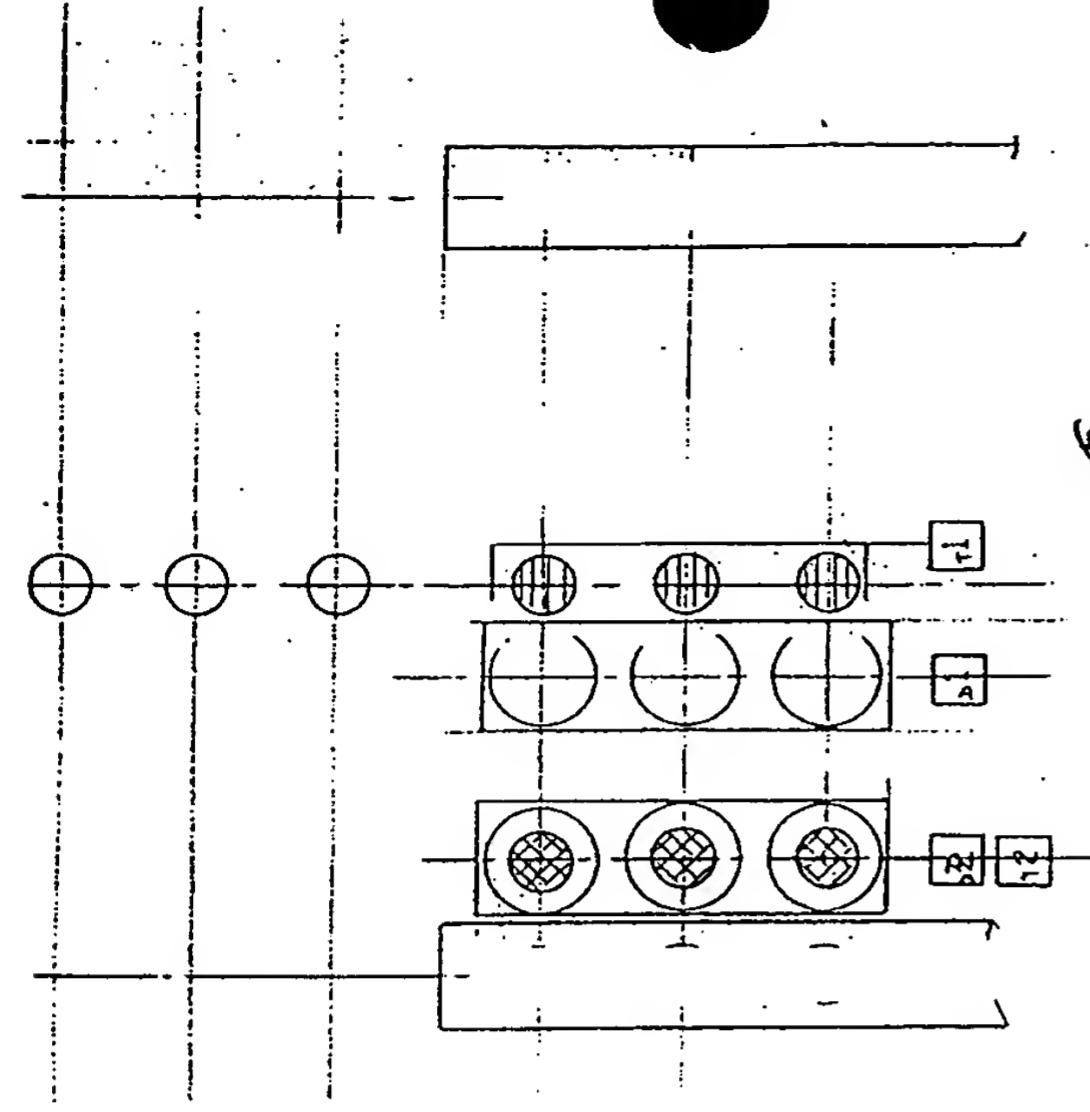

Fig 40

Fig 40

FIGURE 41

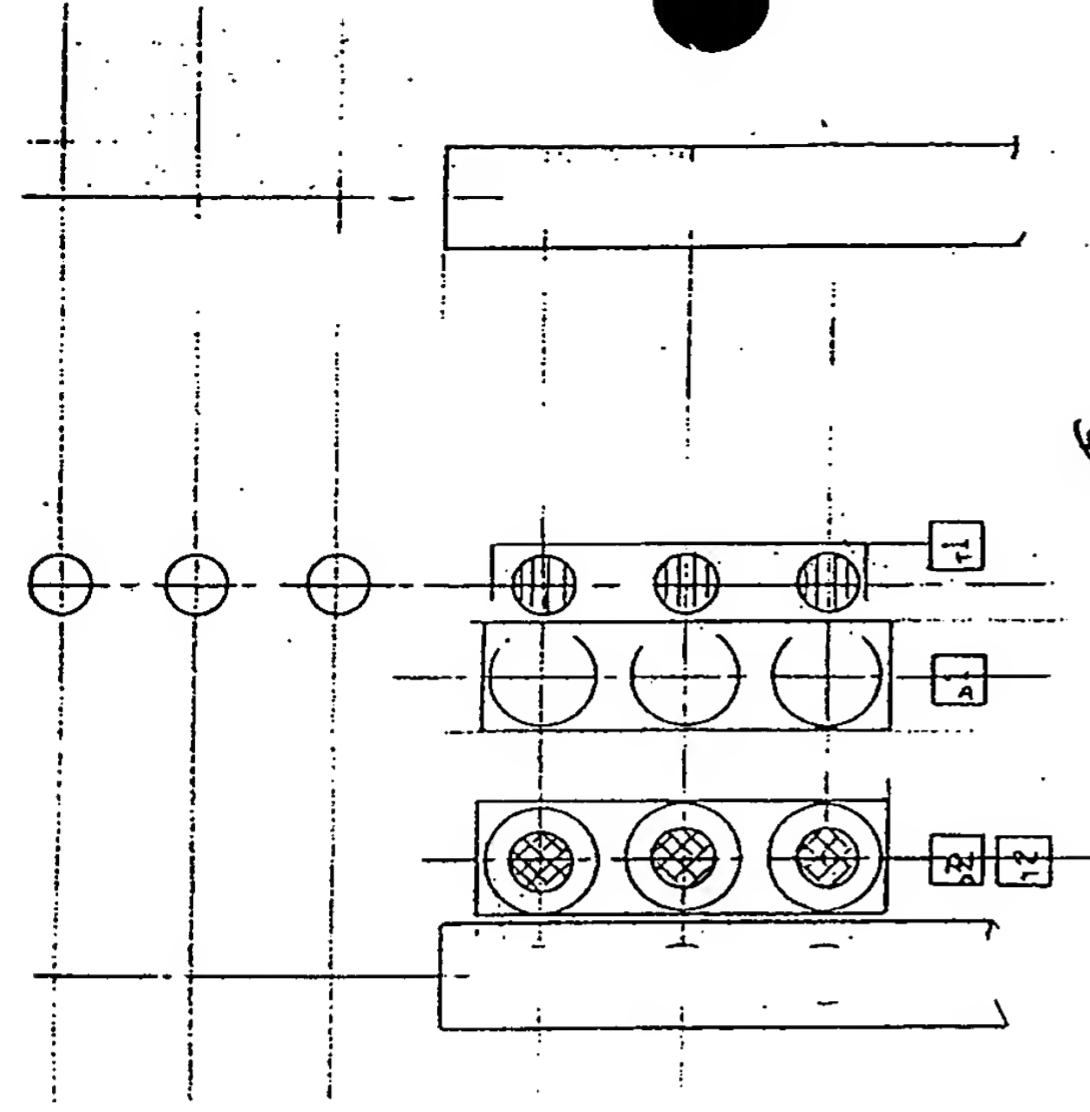

Fig 41

Fig 41

FIGURE 42

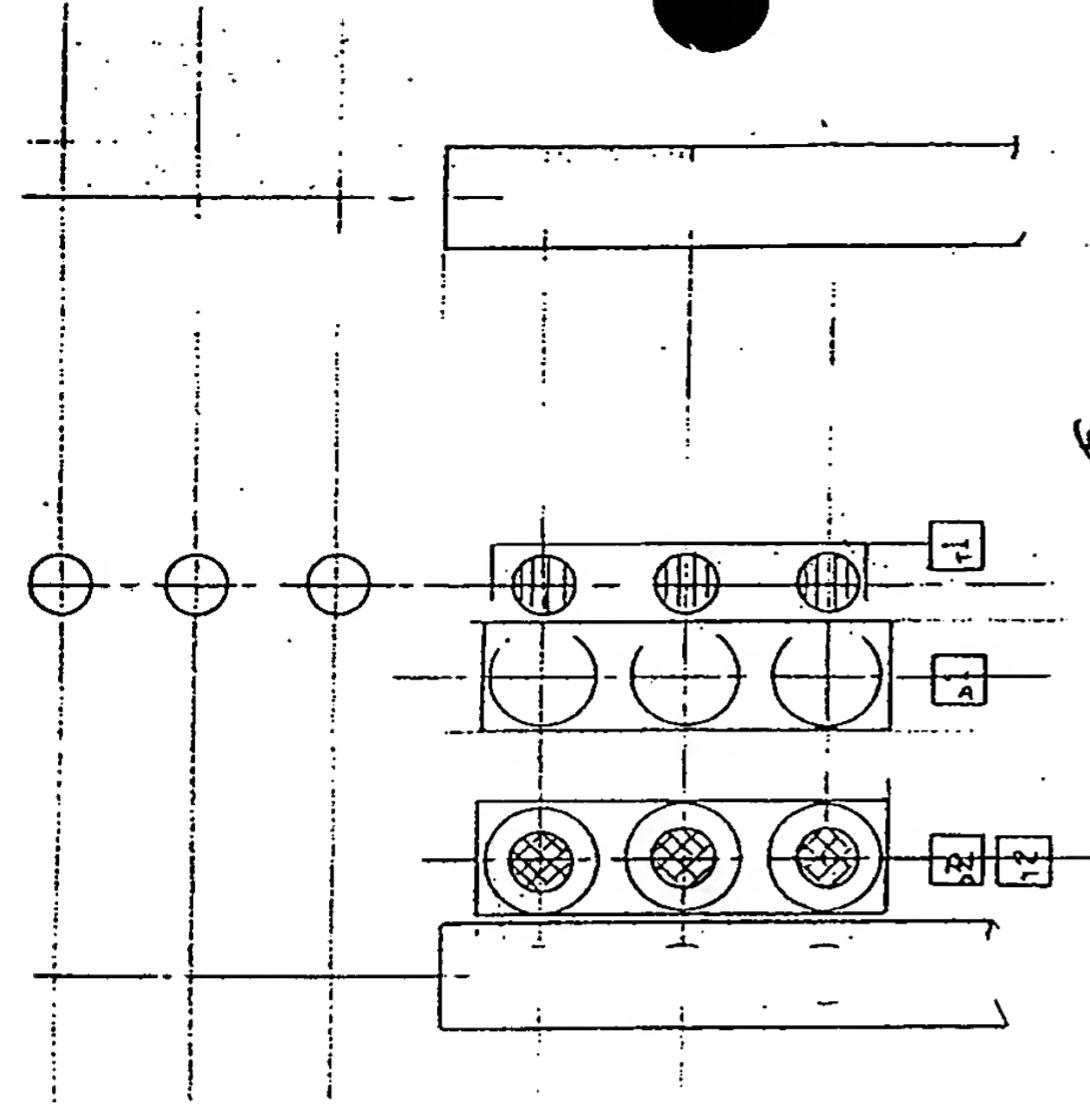

Fig 42

Fig 42

FIGURE 43

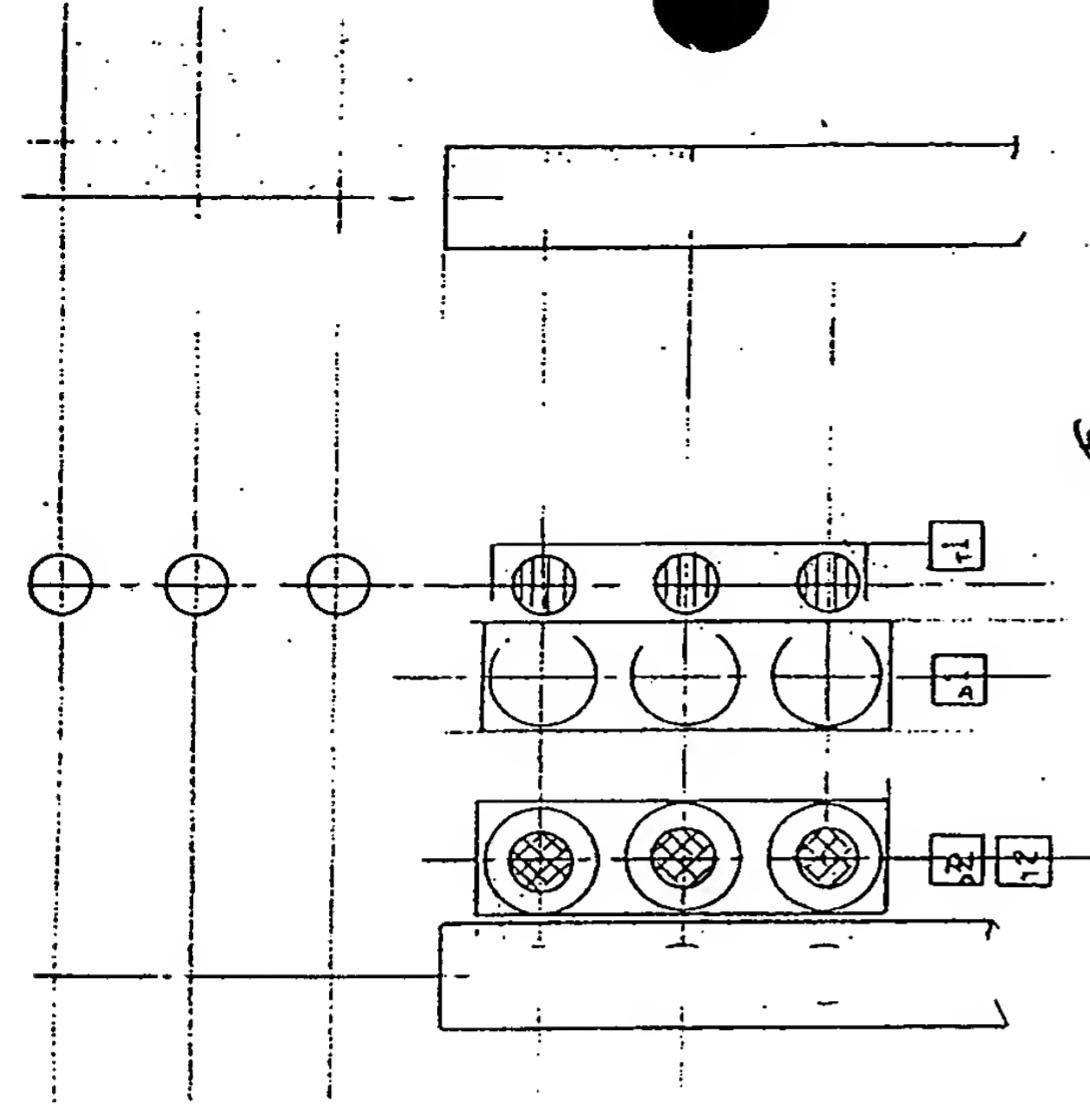

Fig 43

Fig 43

FIGURE 44

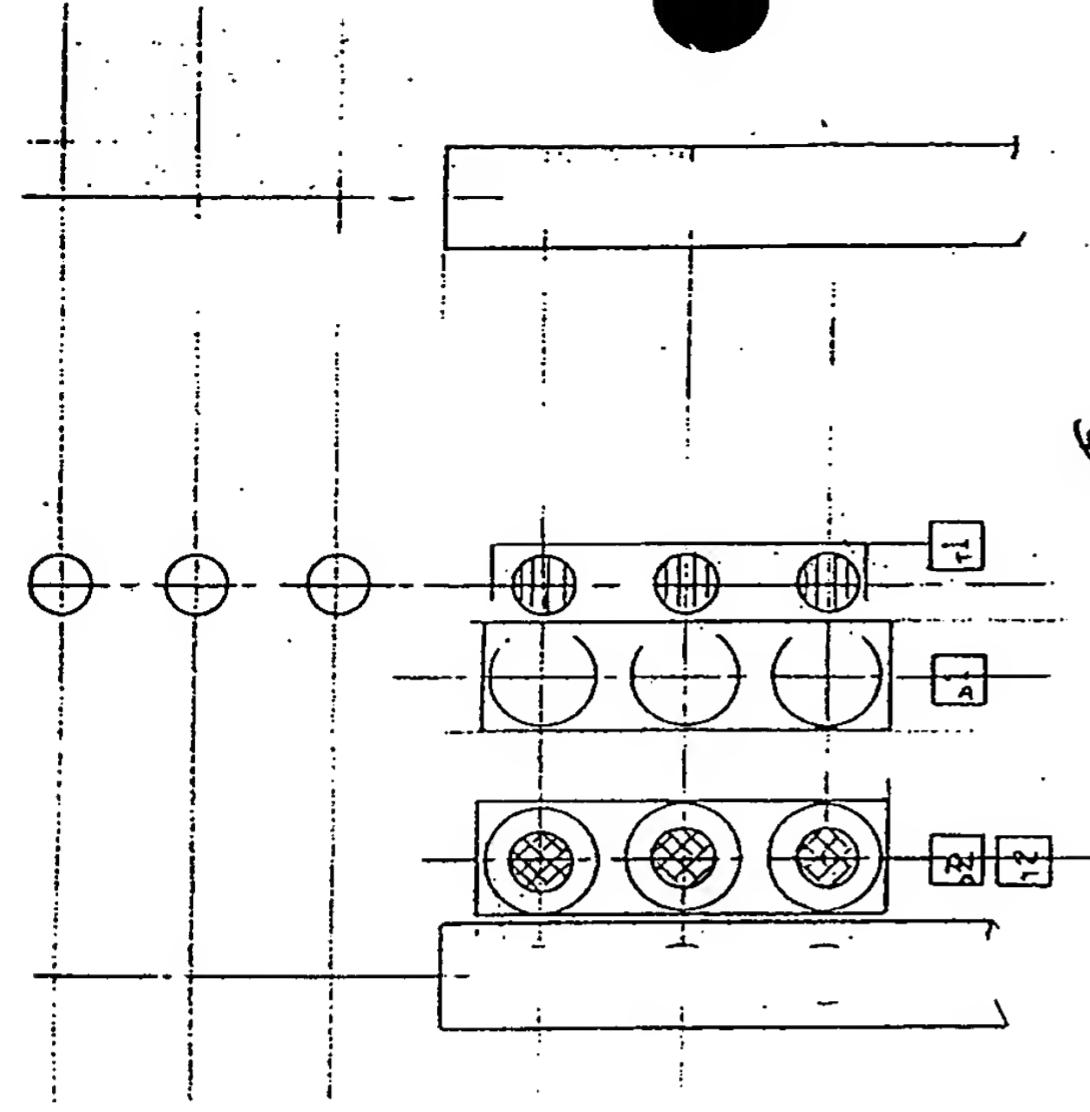

Fig 44

Fig 44

FIGURE 45

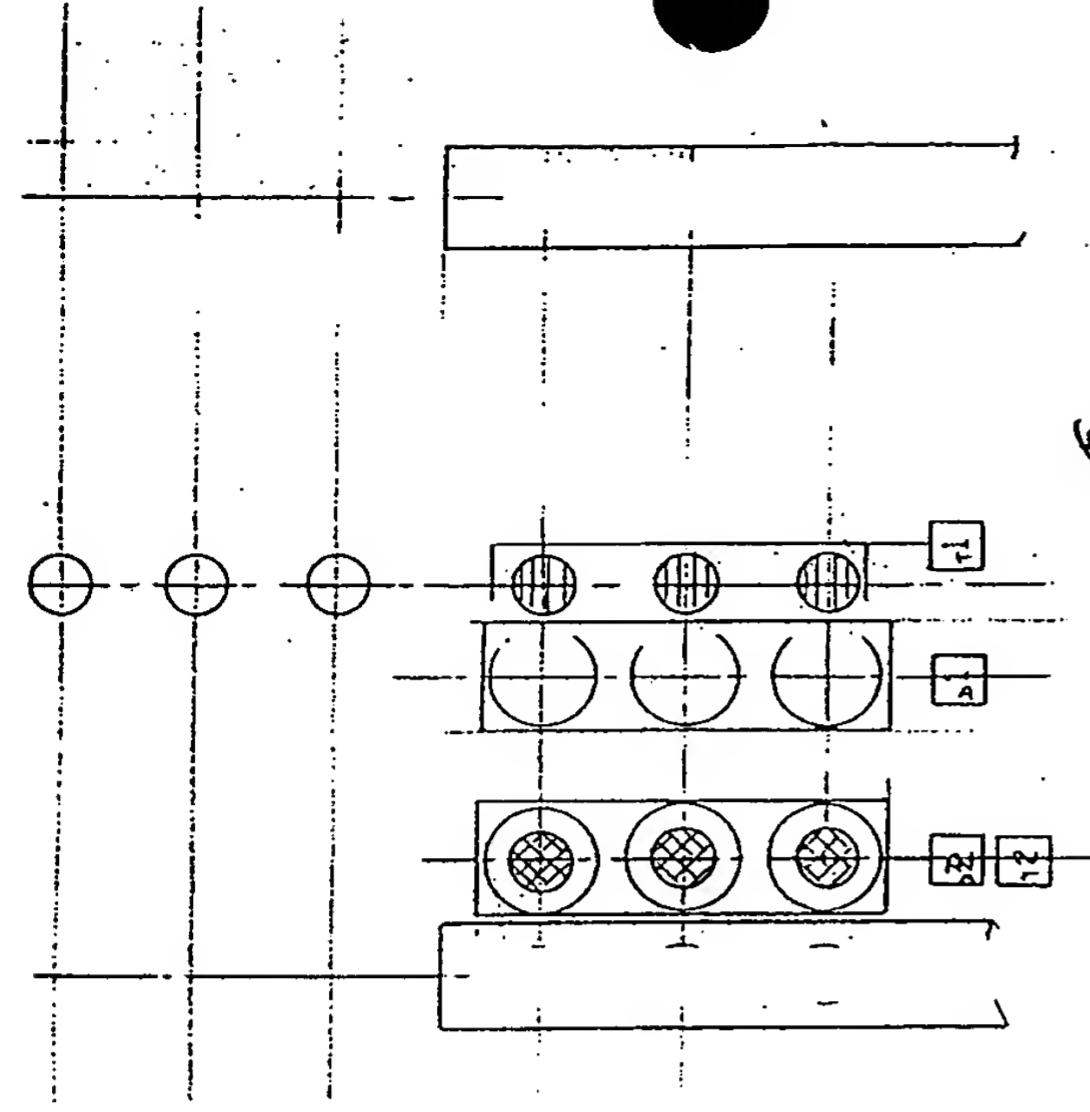

Fig 45

Fig 45

FIGURE 46

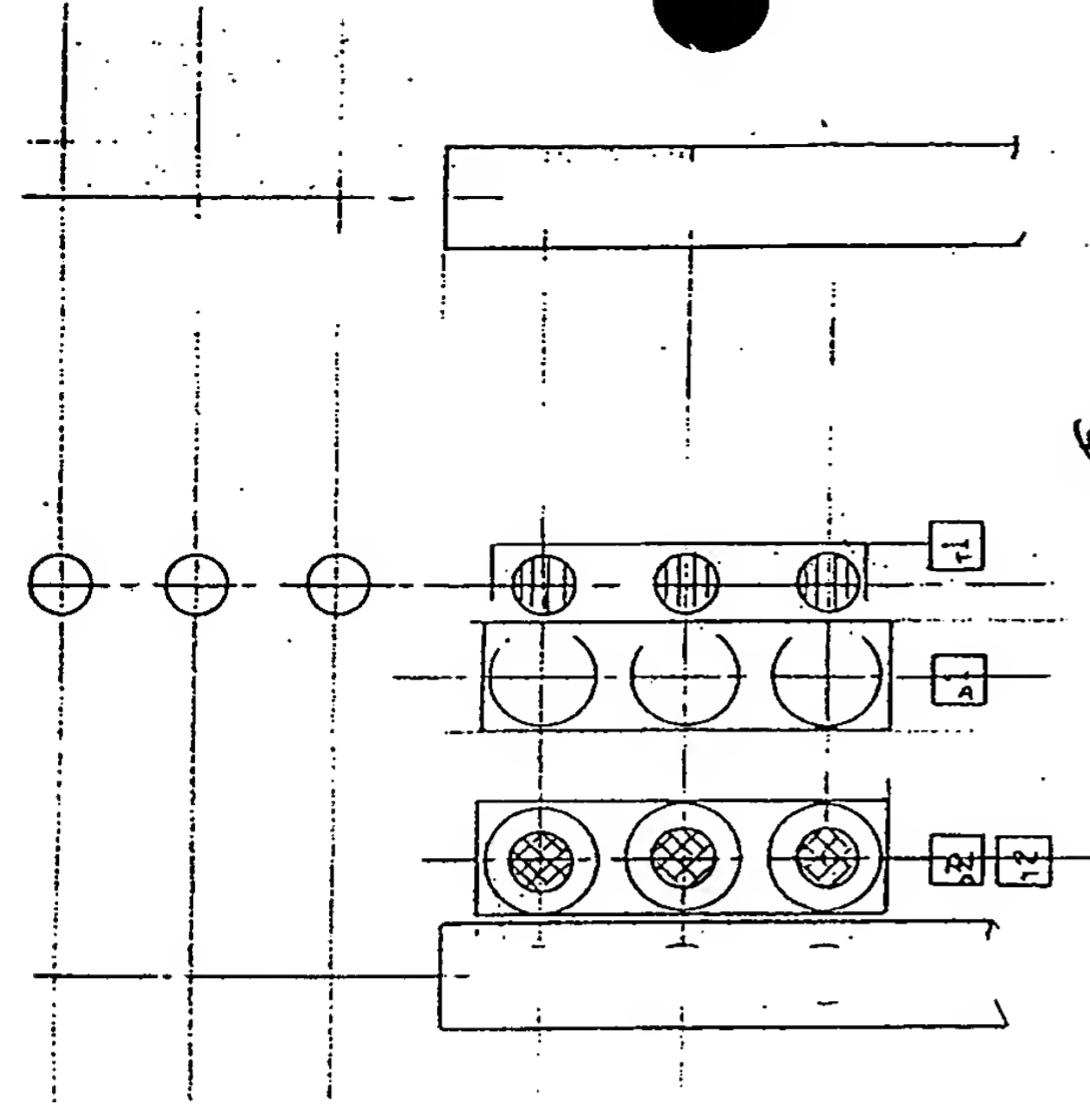

Fig 46

Fig 46

FIGURE 47

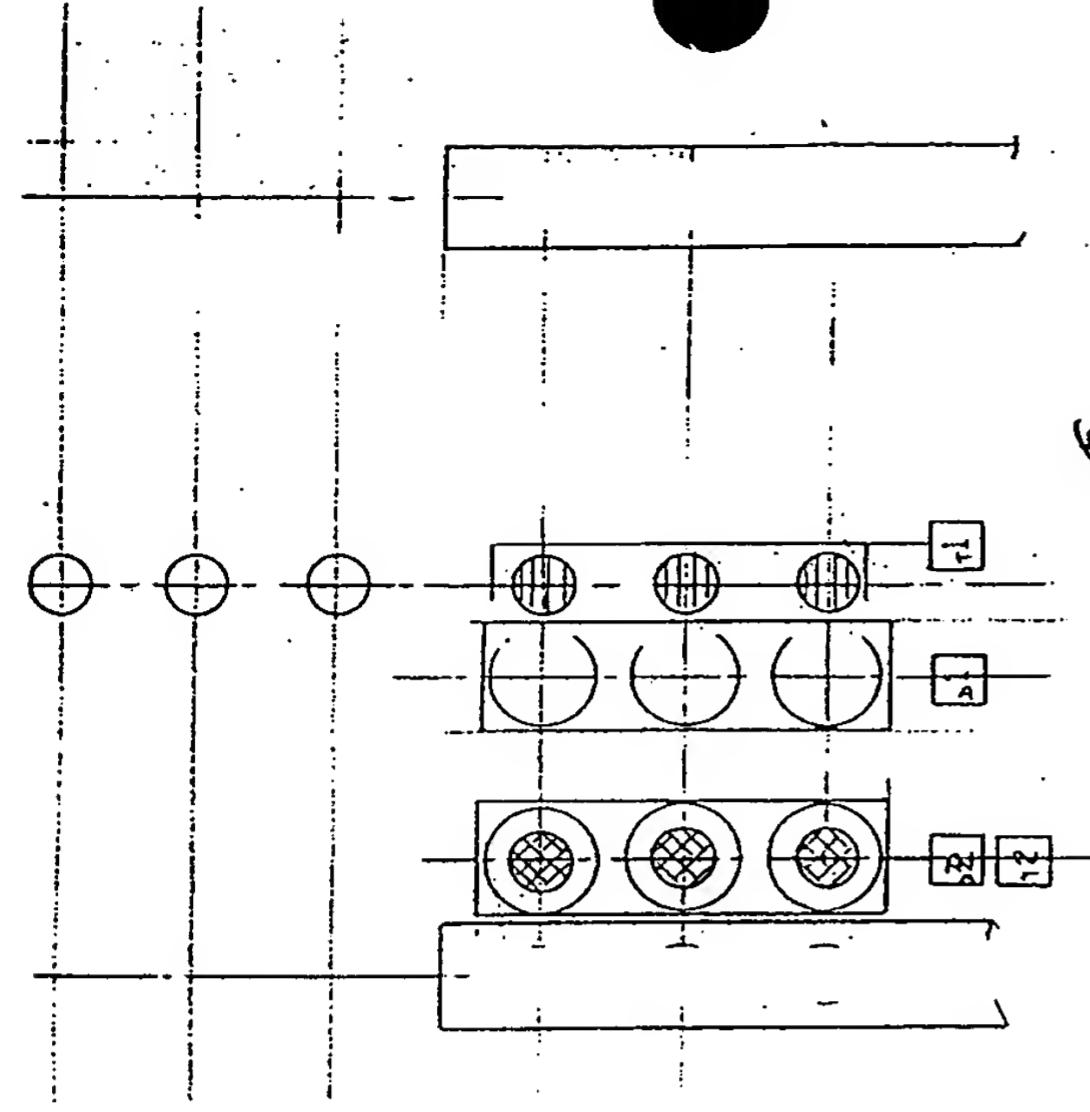

Fig 47

Fig 47

FIGURE 48

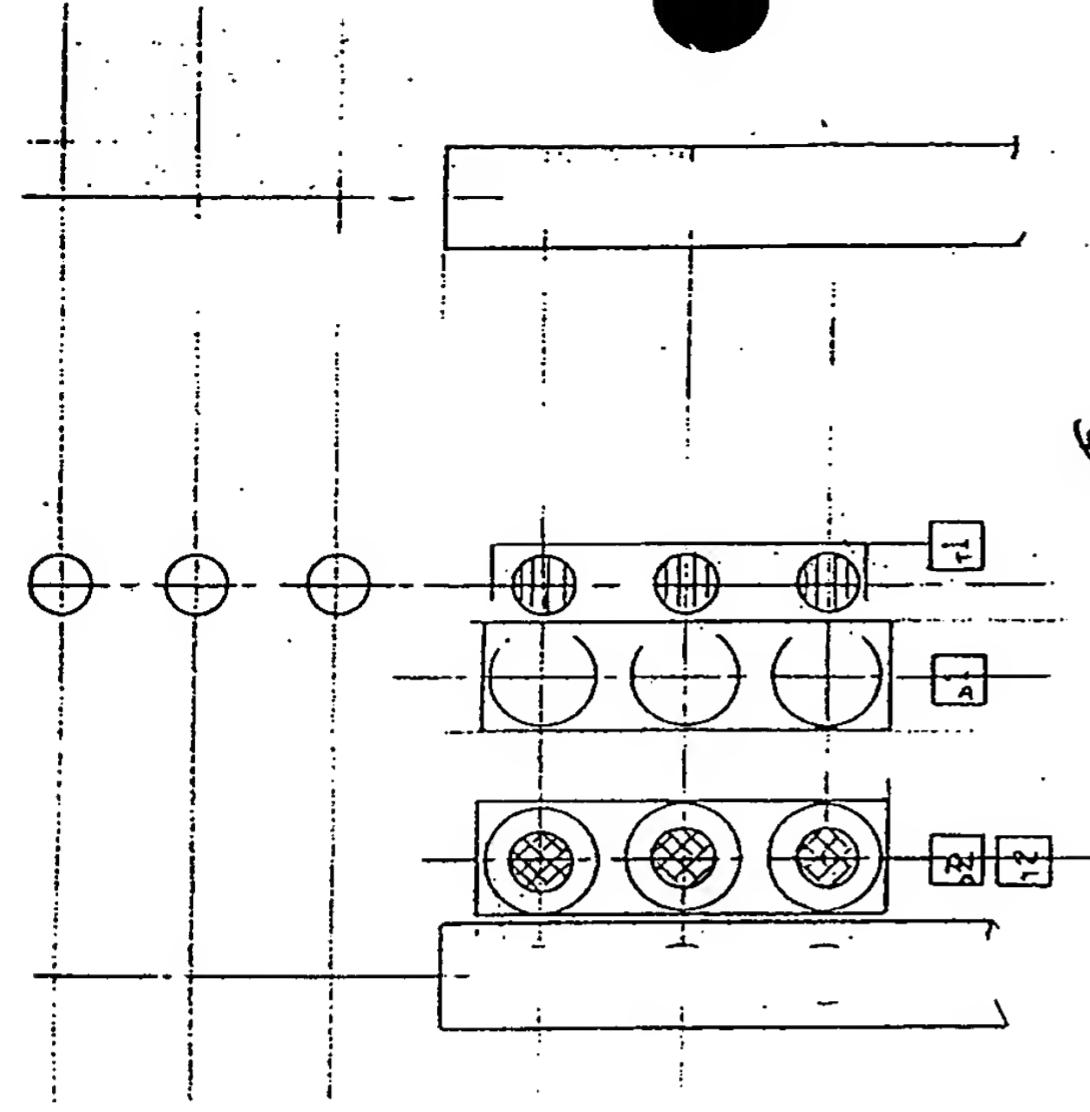

Fig 48

Fig 48

FIGURE 49

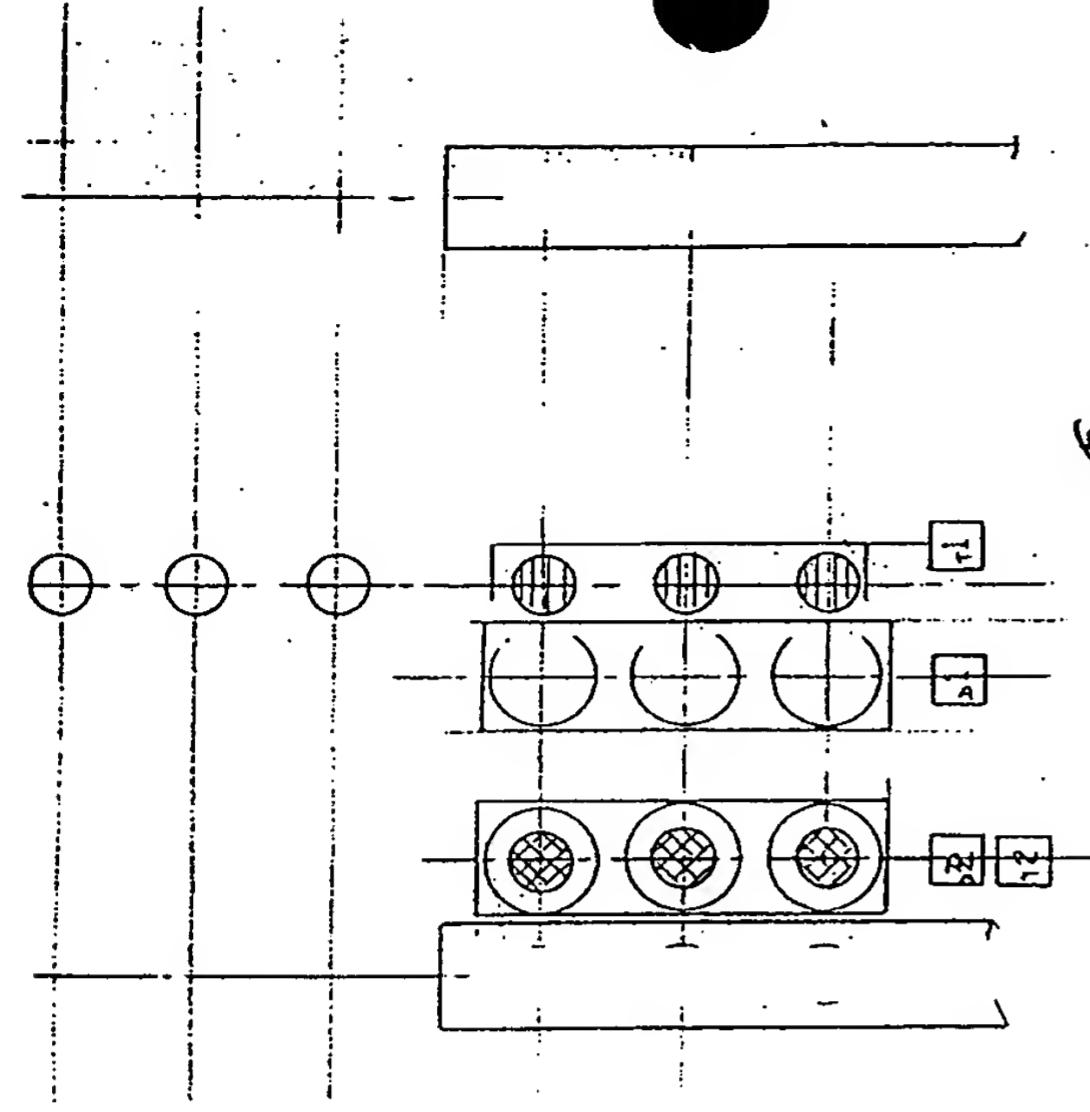

Fig 49

Fig 49

FIGURE 50

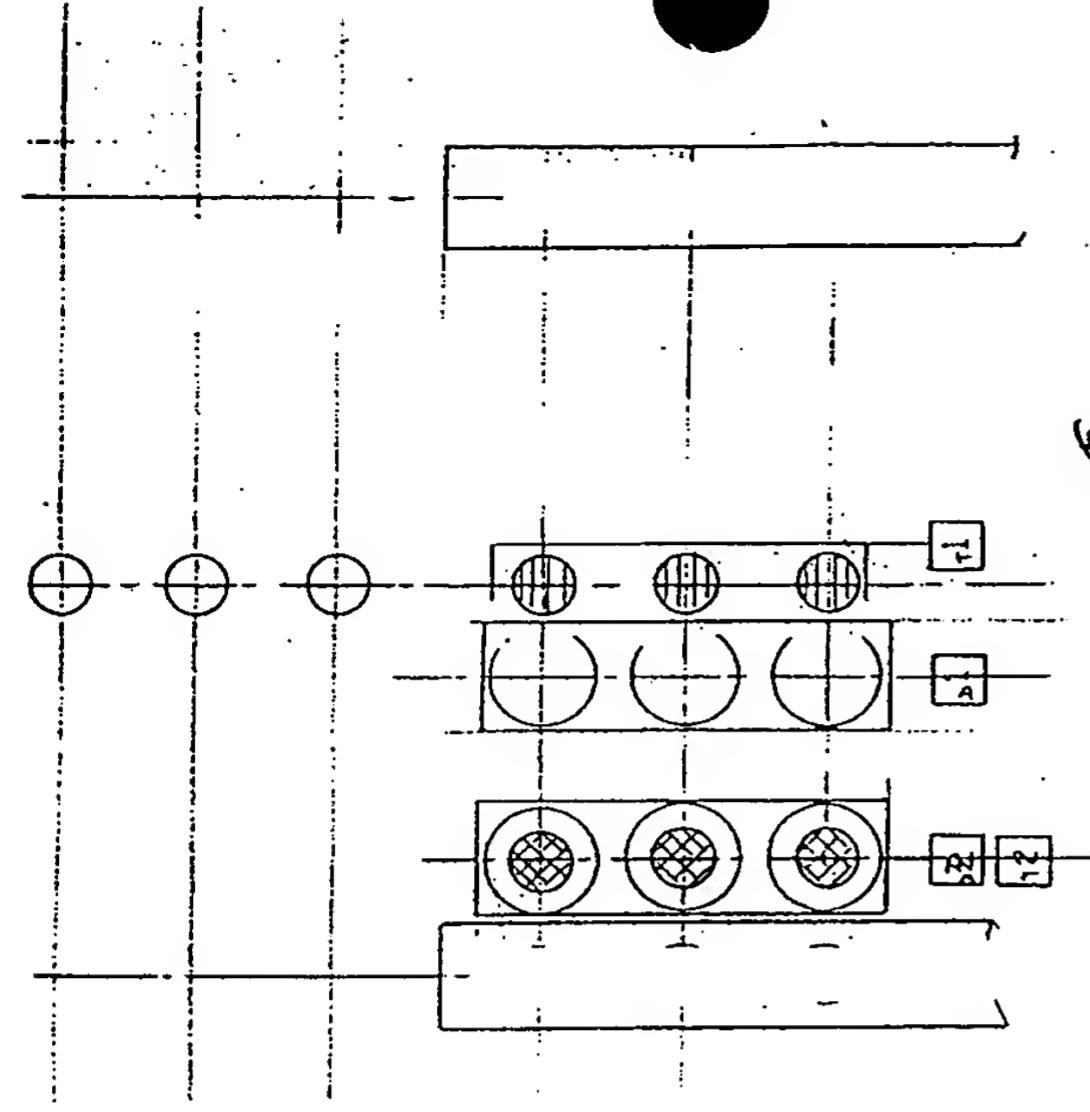

Fig 50

Fig 50

FIGURE 51

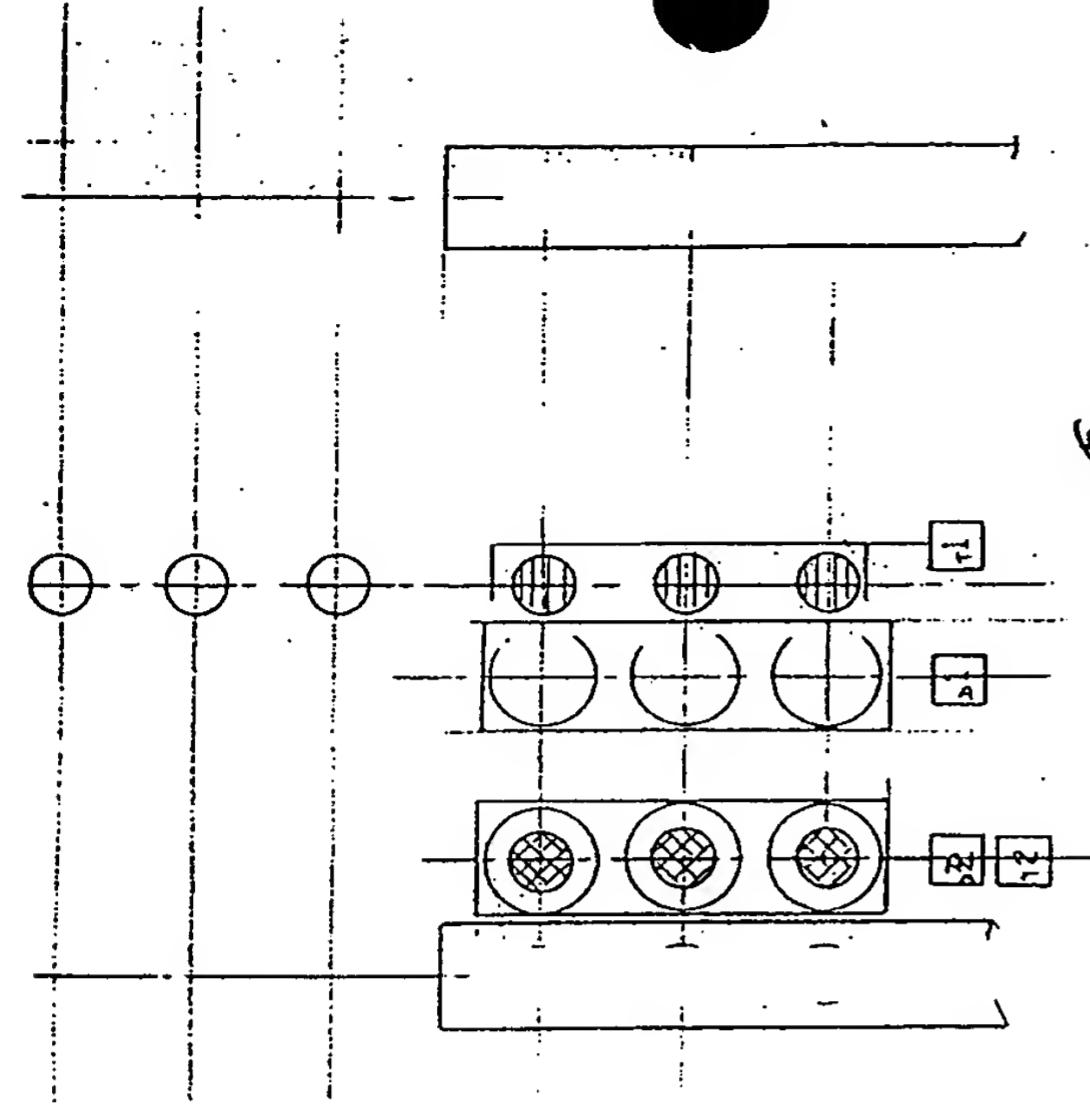

Fig 51

Fig 51

FIGURE 52

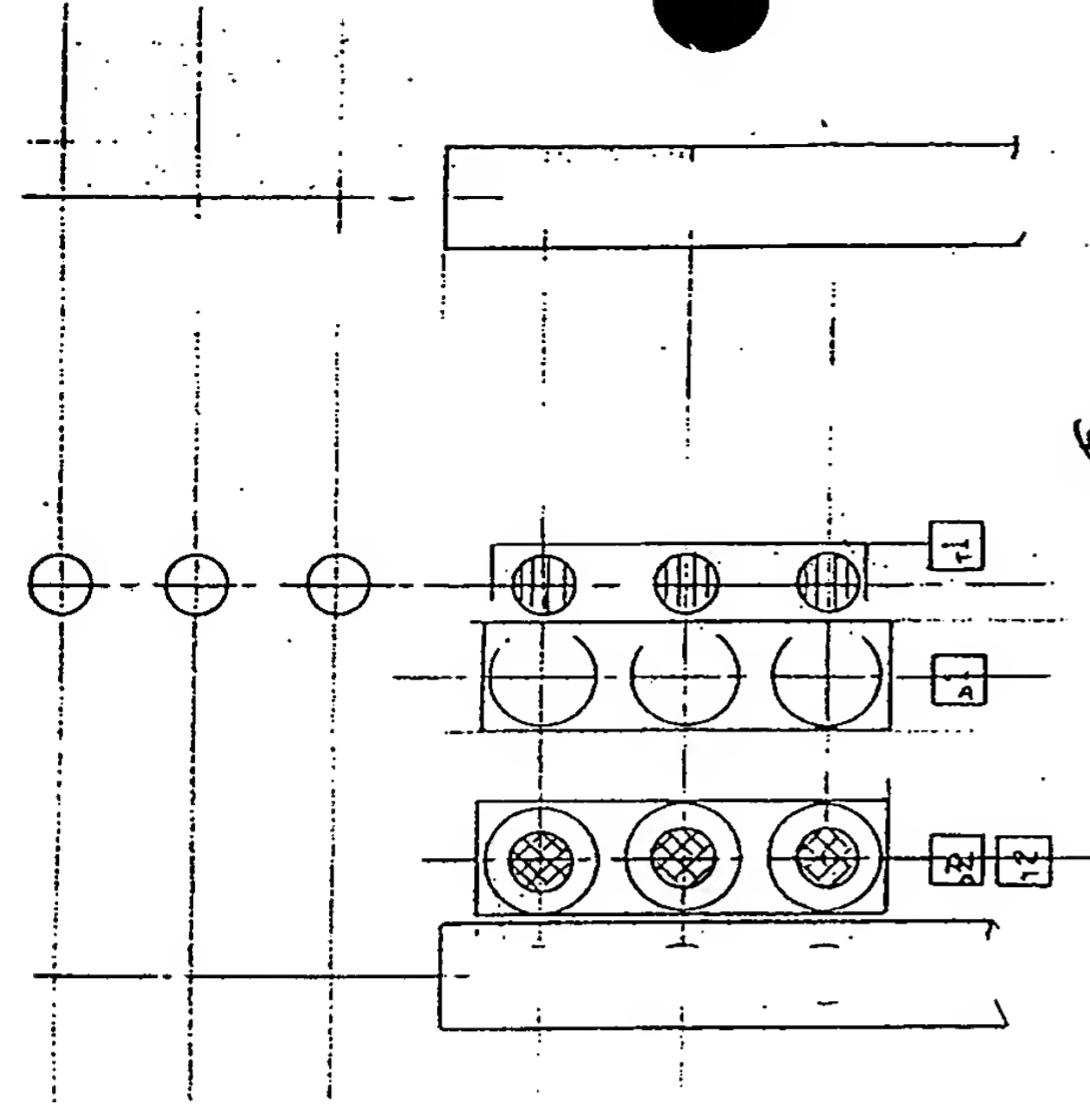

Fig 52

Fig 52

FIGURE 53

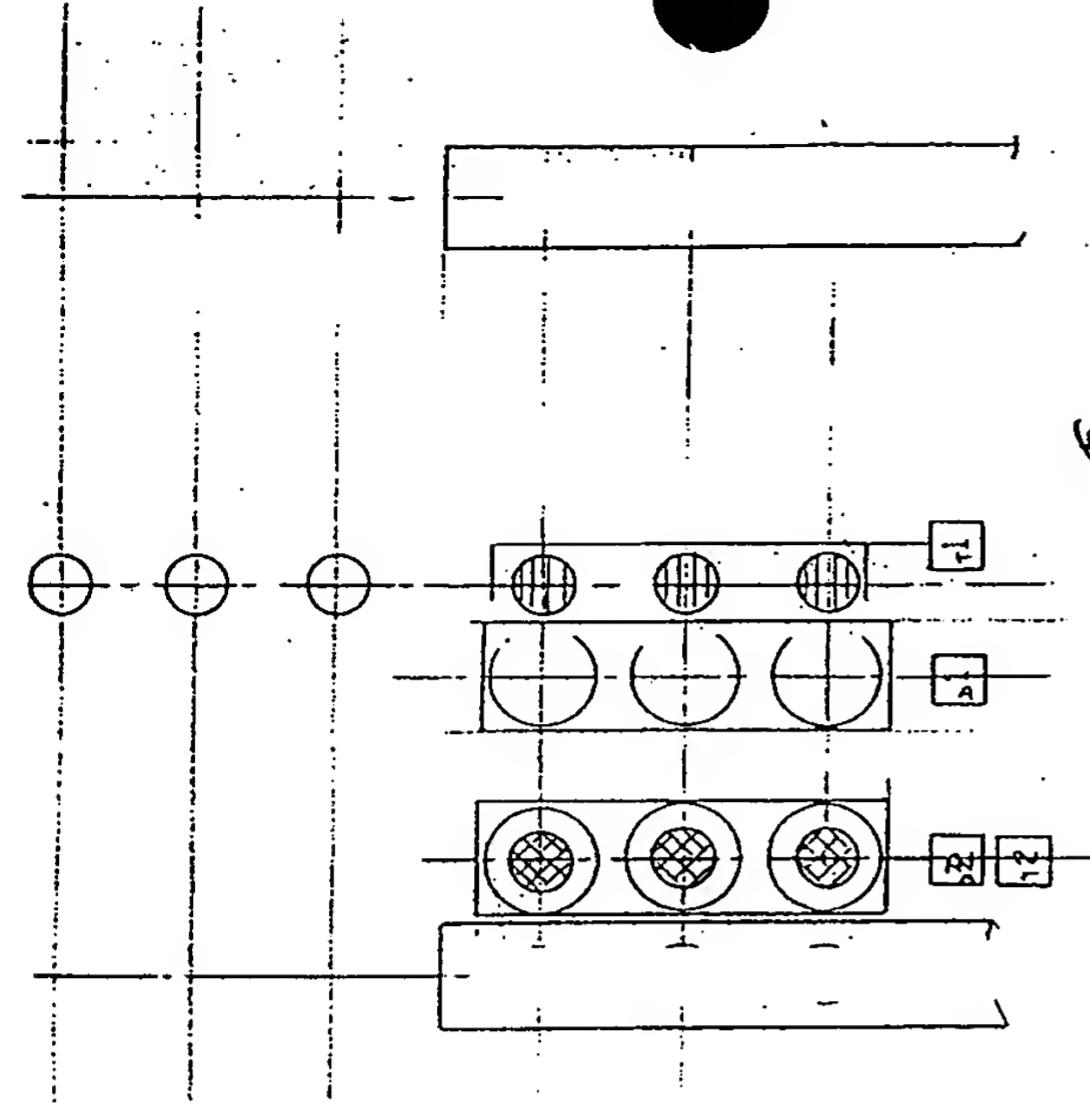

Fig 53

Fig 53

FIGURE 54

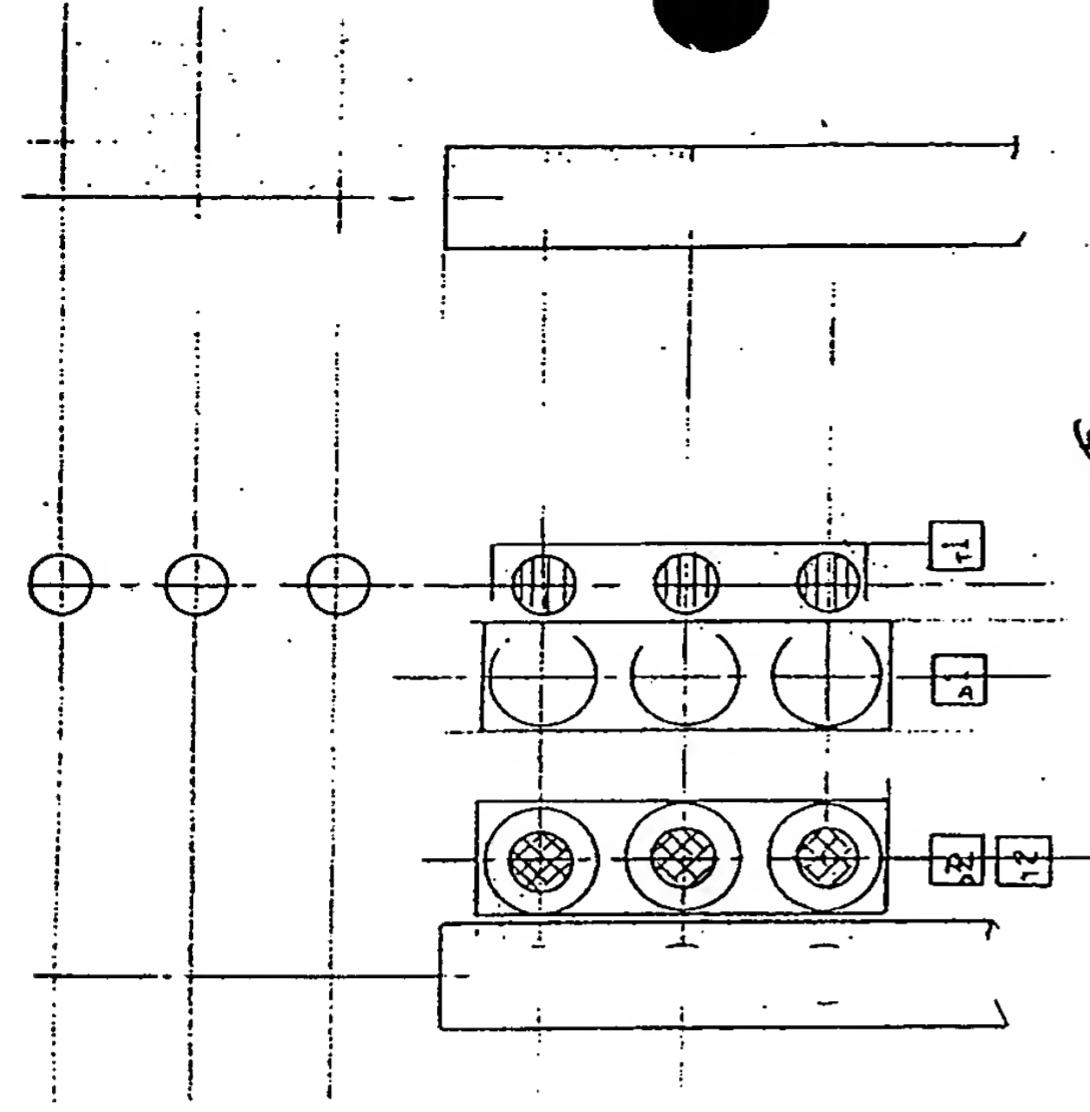

Fig 54

Fig 54

FIGURE 55

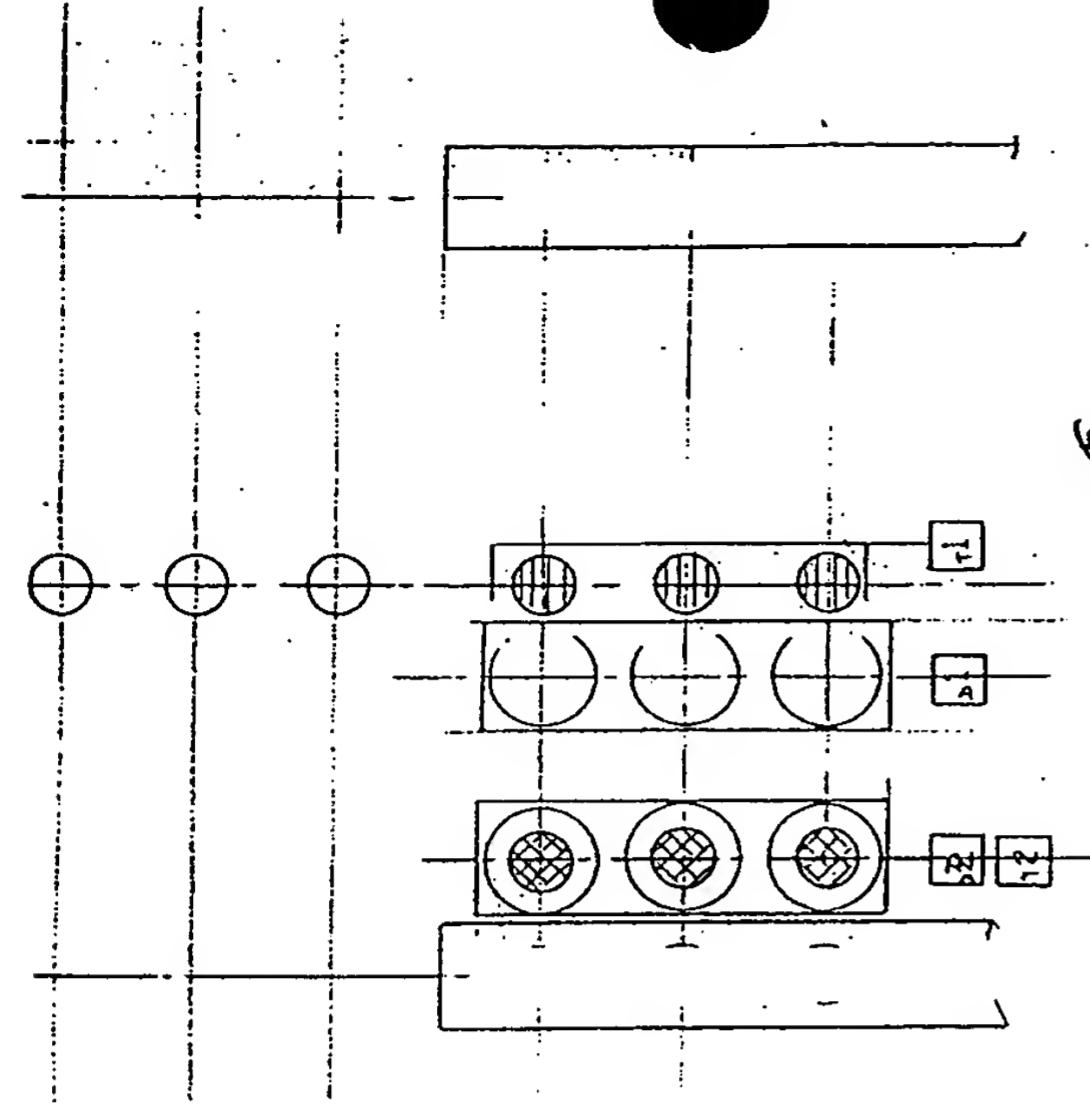

Fig 55

Fig 55

FIGURE 56

1.000000 - 1.000000





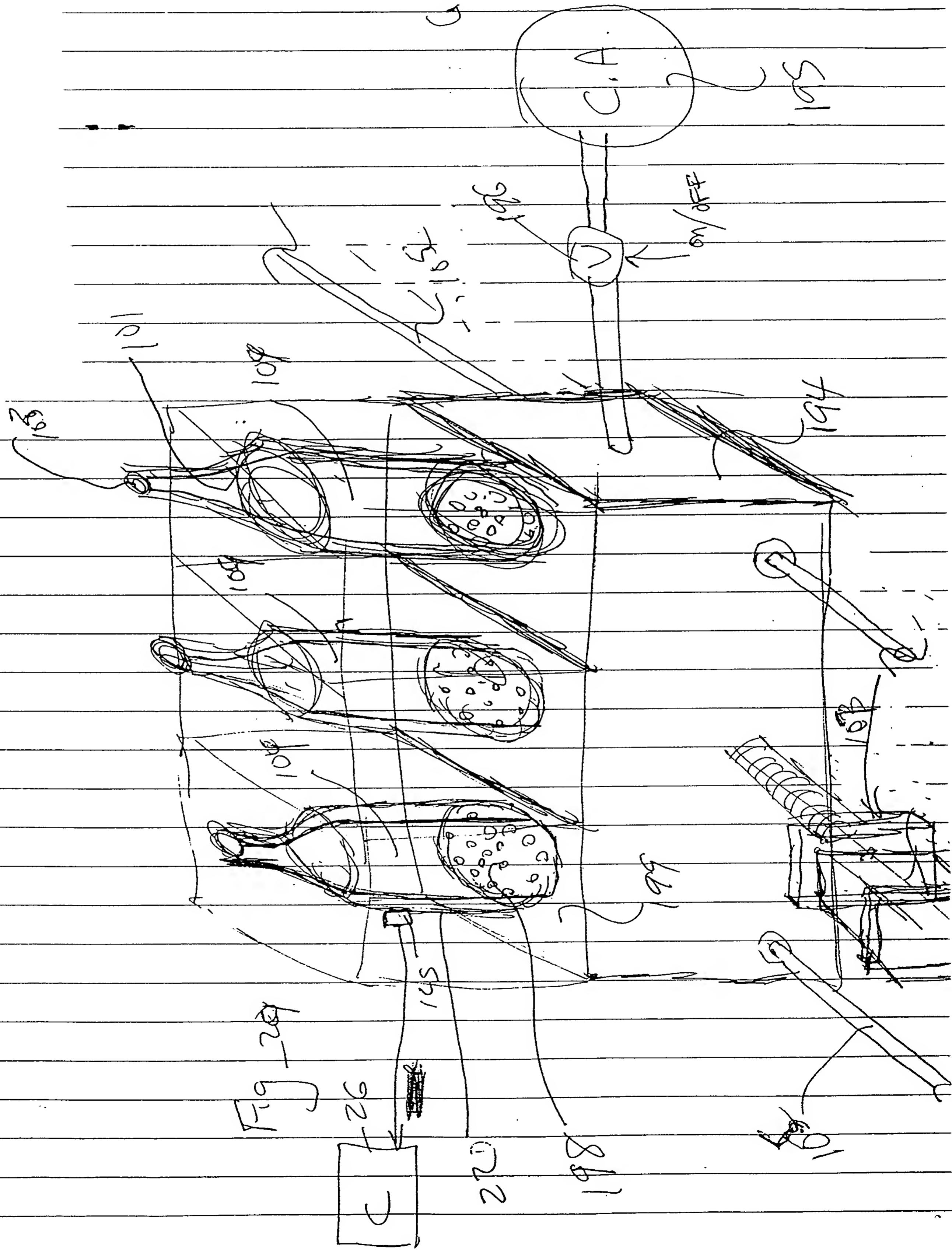

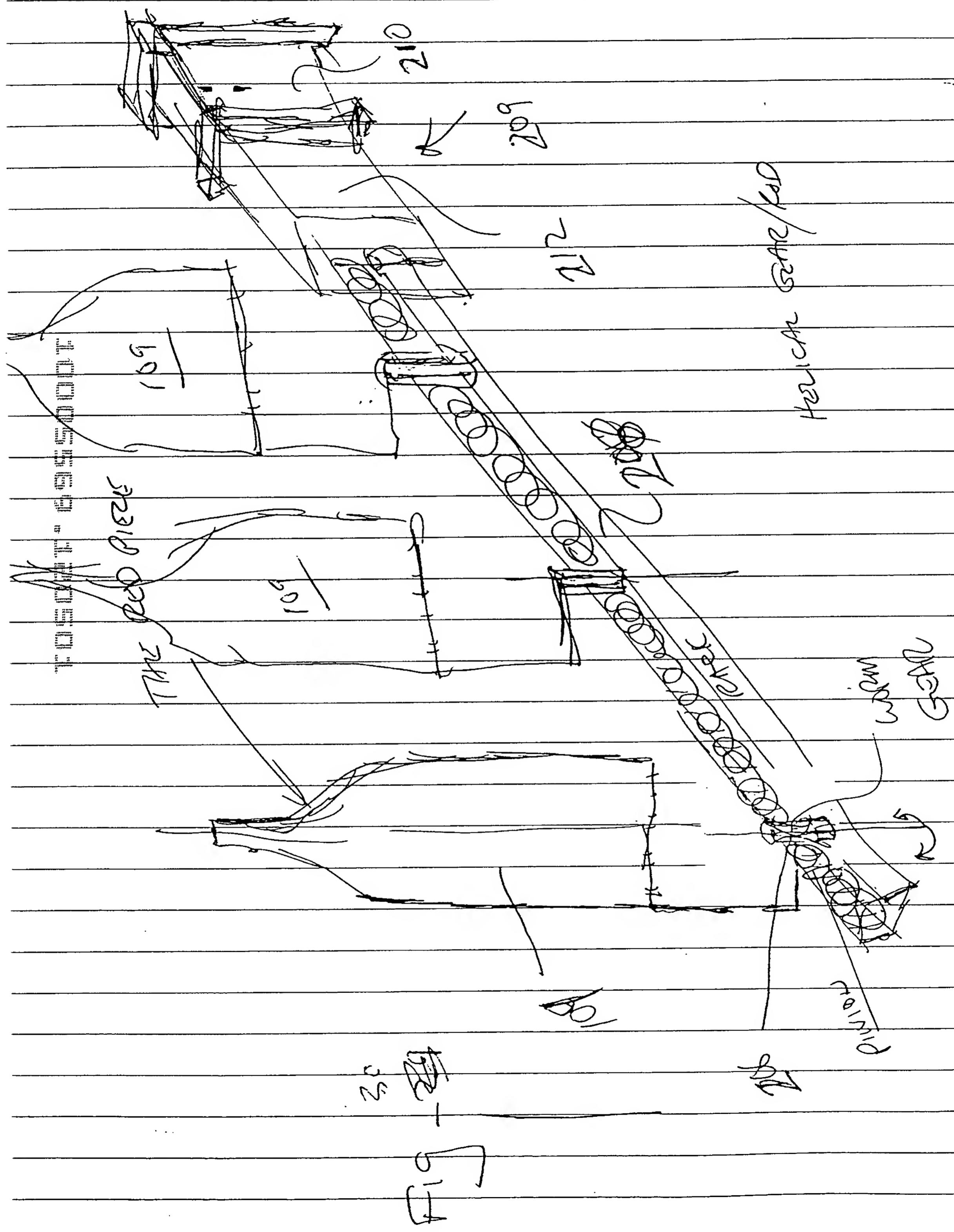

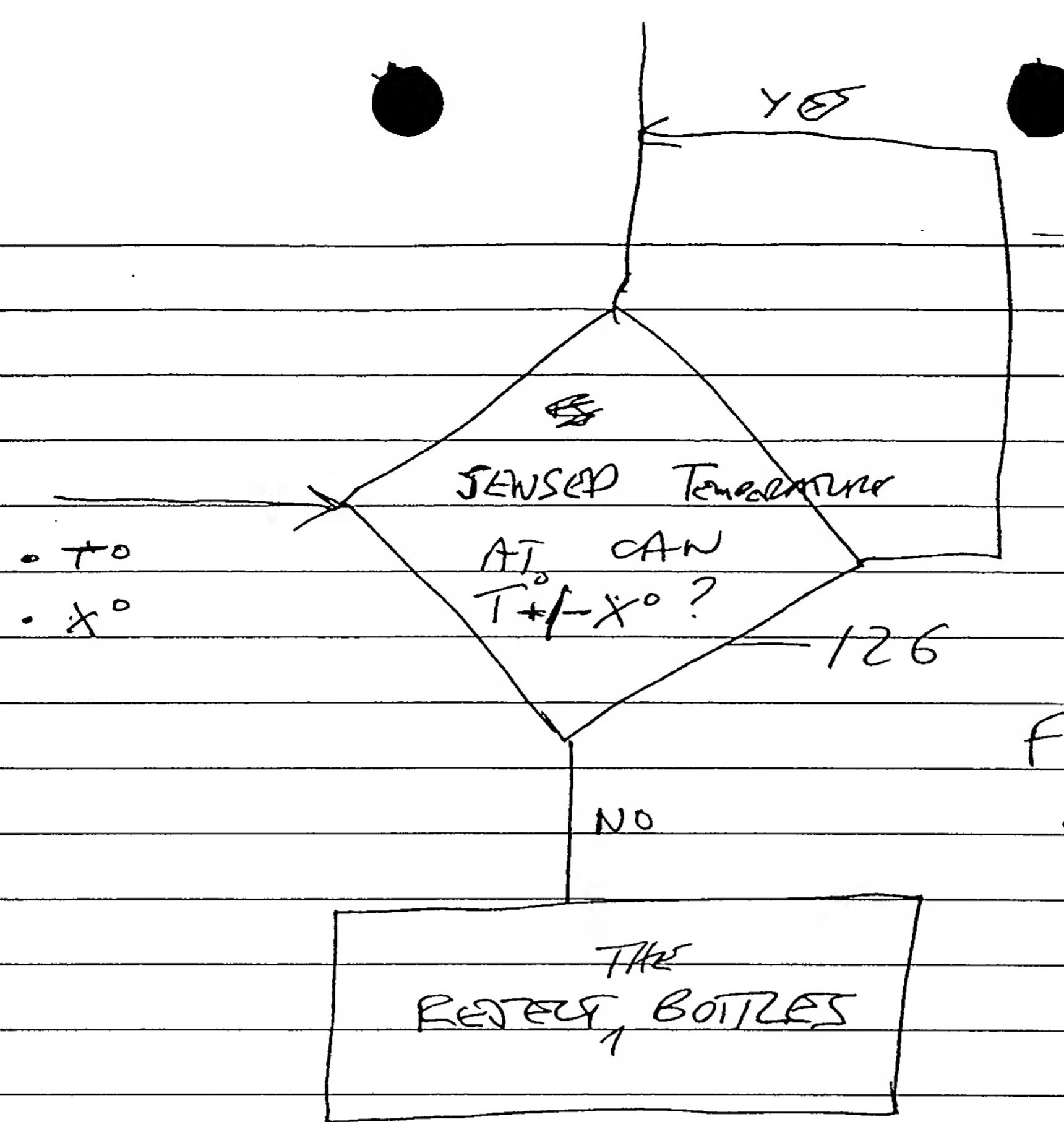

Fig - 31

1.0001000000000001

ALCOHOLIC STATE - 1200 ml

Fig - 31

Brown position

ANESTHESIC POINT

decubitus TUNNEL

THORACIC ABDOMEN
DORSAL PRACTICE
MUSCLES

posterior
view

THORACIC
DORSAL